



① Single umbilicated pustular lesion on leg



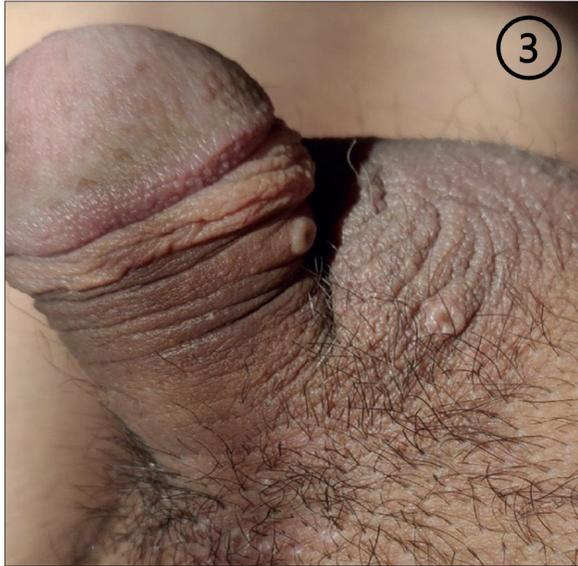

③ Multiple umbilicated pustular lesions on the penile shaft



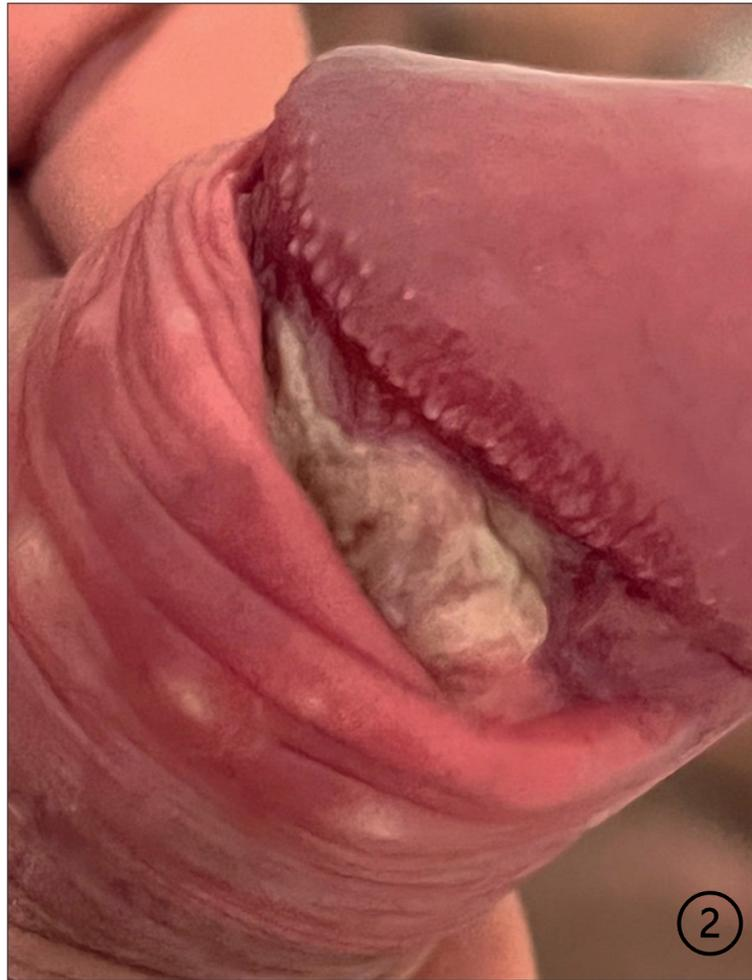

② Multiple coalescing lesions on the penile sulcus and multiple non-coalescing lesions on the penile shaft



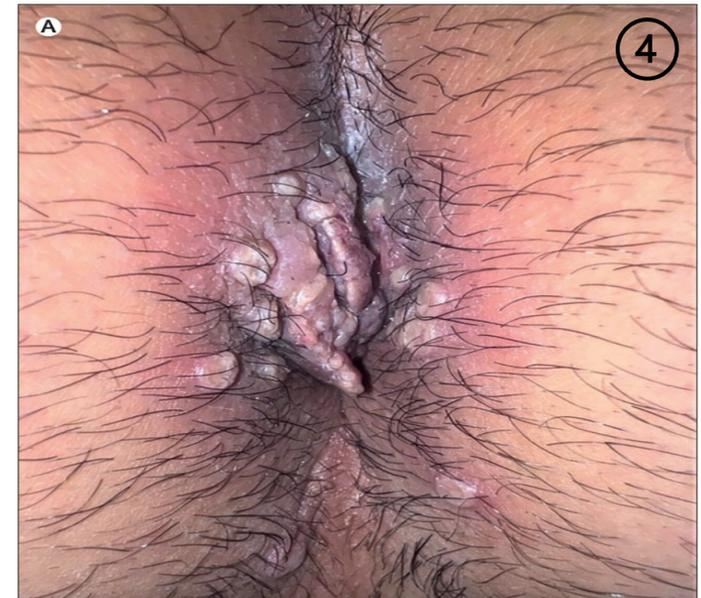

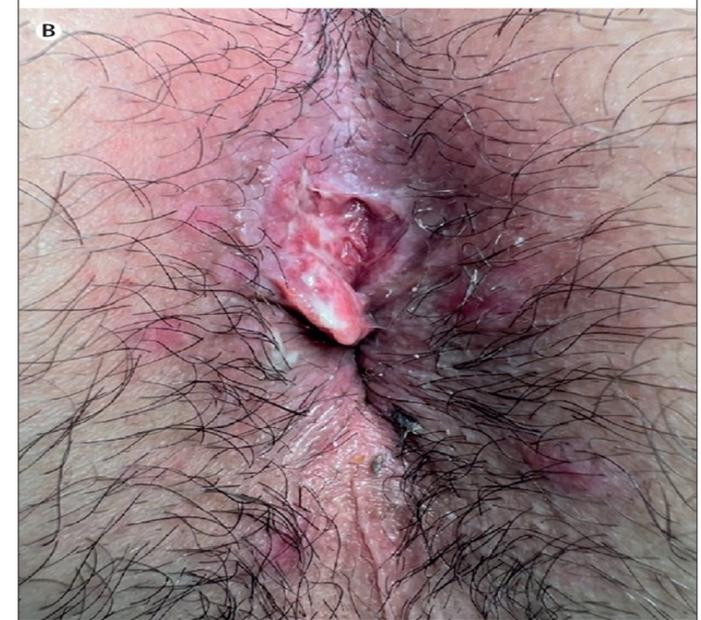

④ Multiple ulcerative lesions on perianal skin (A) progressing into a large coalescing ulcerative lesion (B) (Pictures were taken 10 days apart.)

Pictures source: Nicolò Girometti MD et al Demographic and clinical characteristics of confirmed human monkeypox virus cases in individuals attending a sexual health centre in London, UK: an observational analysis.