



Figure 1 multiple erythematous follicularly based papules over the back



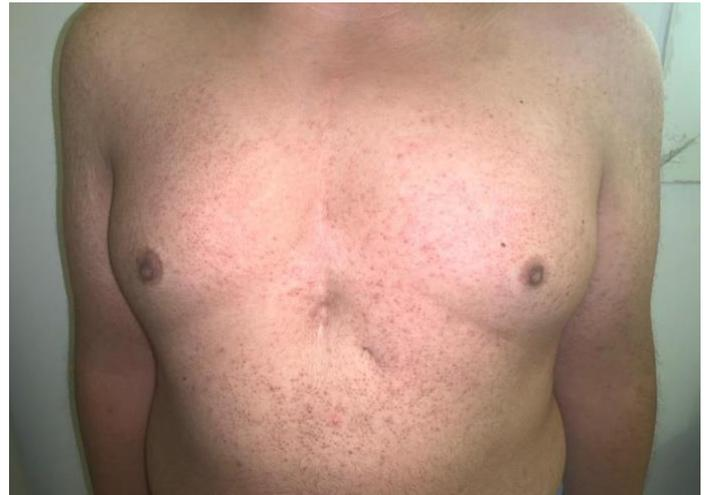

Figure 4 multiple erythematous follicularly based papules over the chest



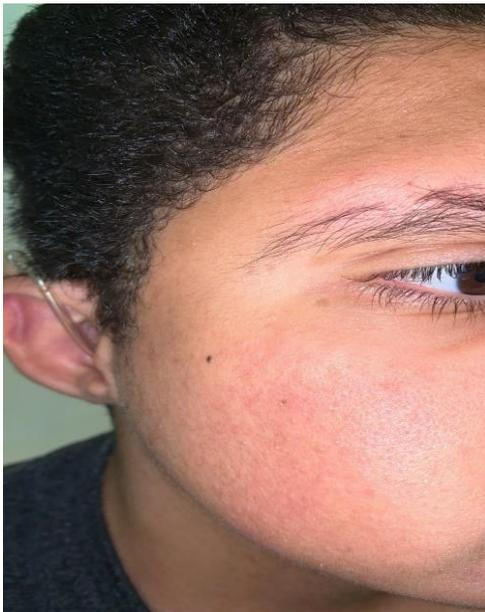

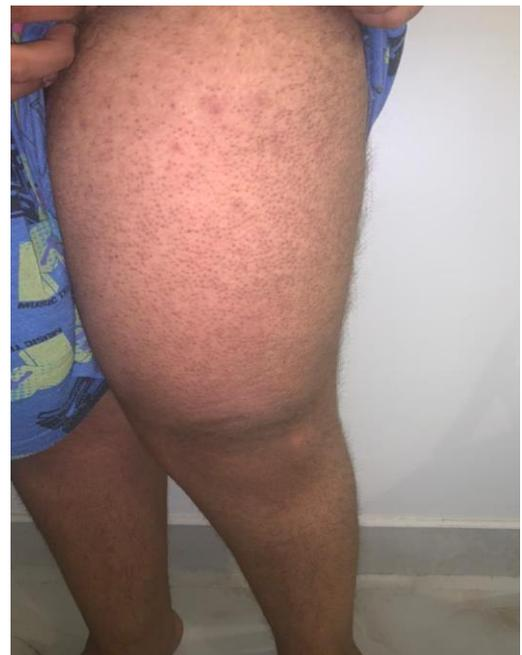

Figure 3 - Multiple erythematous follicular based papules involving patient's face

Figure 2 - Multiple erythematous follicular based papules involving left thigh