

Neuromyelitis Optica spectrum disorder co-existing with antiphospholipid syndrome: A case report

Gidion Edwin¹, Francis Msagati¹, Francisca Komanya², Baraka Alphonse³, John Meda⁴, and Azan Nyundo⁵

¹University of Dodoma College of Health and Allied Sciences

²The Benjamin Mkapa Hospital

³the benjamin mkapa hospital

⁴University of Dodoma

⁵The University of Dodoma College of Health Sciences

May 07, 2024

Hosted file

NMOSD_case report (1).docx available at <https://authorea.com/users/754925/articles/917796-neuromyelitis-optica-spectrum-disorder-co-existing-with-antiphospholipid-syndrome-a-case-report>





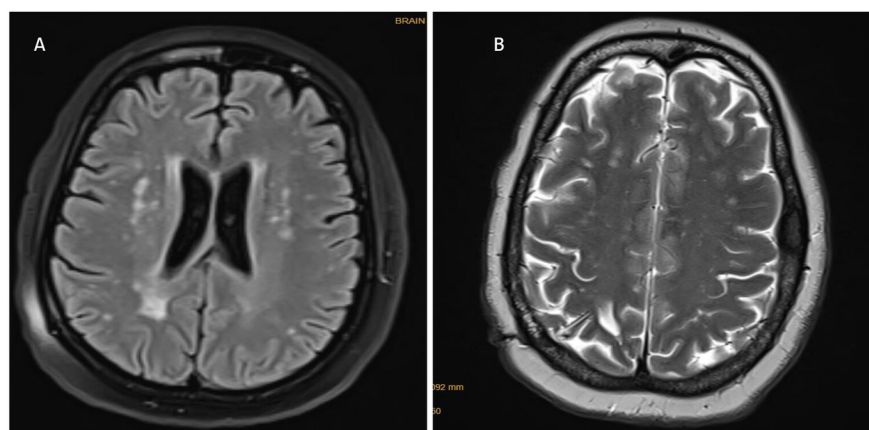

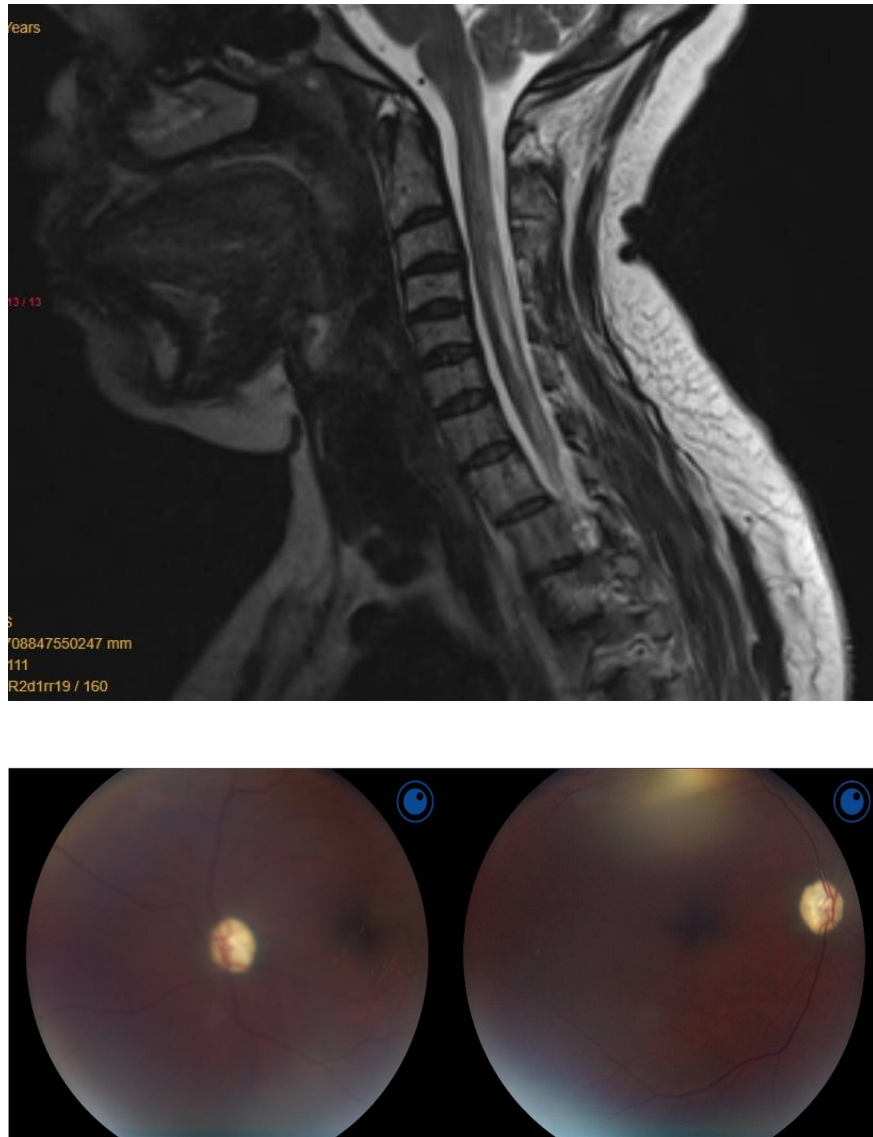

Hosted file

table 1_NMOSD.docx available at <https://authorea.com/users/754925/articles/917796-neuromyelitis-optica-spectrum-disorder-co-existing-with-antiphospholipid-syndrome-a-case-report>