

Double-Positive Anti-GBM and ANCA Vasculitis : 2 case reports and review of the literature

Selim BENHADDA¹, Manal Nmili¹, Nada Nassiri¹, Loubna Benamar¹, Naima Ouzeddoun¹, and Tarik Bouattar¹

¹Ibn Sina University Hospital Center

April 29, 2024

Double-Positive Anti-GBM and ANCA Vasculitis : 2 case reports and review of the literature

Key clinical message :

Double-positive patients (DPPs), characterized by the simultaneous presence of anti-neutrophil cytoplasmic antibody (ANCA) and anti-glomerular basement membrane (anti-GBM) antibodies, represent a rare subset in systemic vasculitis. We present two cases of DPPs with renal involvement and review the existing literature to elucidate the clinical characteristics, histopathological findings, management strategies, and prognostic outcomes associated with this condition. Both cases exhibited renal involvement with rapidly progressive glomerulonephritis, requiring renal replacement therapy. Renal biopsies confirmed crescentic glomerulonephritis with features of both anti-GBM disease and ANCA-associated vasculitis. Management included high-dose glucocorticoids, cyclophosphamide, and consideration of plasma exchanges. Double-positive ANCA and anti-GBM vasculitis pose challenges in management and prognosis. Further research is essential to improve therapeutic strategies for this rare and heterogeneous condition.

Introduction :

Double positive patients (DPPs), characterized by the simultaneous presence of anti-neutrophil cytoplasmic antibody (ANCA) and anti-glomerular basement membrane (anti-GBM) antibodies, represent a rare subset in systemic vasculitis [1] . DPPs exhibit a unique clinical and immunological profile, with prevailing myeloperoxidase (MPO)-ANCA antibodies and occasional cases of triple positivity [2] . DPPs present with multi-organ symptoms with a renal involvement similar to their single positive counterparts [1,9,12] . Renal histopathology reveals features of both anti-GBM disease and ANCA-associated vasculitis. Despite aggressive immunosuppression, DPPs often experience diminished renal recovery, challenging traditional therapeutic approaches. [10,17] Prognostic outcomes remain conflicting, underscoring the need for larger and standardized studies . We present this cases to underscore the renal involvement in DPPs and the importance of clearer understanding of the factors influencing outcomes in this specific patient population.

Case report :

Case 1 :

A 79-year-old female with a history of inflammatory arthralgia affecting the small joints of the hands presented with oliguria , hematuria, proteinuria, and elevated serum creatinine levels. She had no previous history of autoimmune diseases or notable family medical history. Physical examination revealed no overt signs of systemic vasculitis, no respiratory symptoms or hemoptysis. Laboratory investigations indicated renal involvement.

Investigations:

Laboratory tests revealed elevated serum creatinine (1043 $\mu\text{mol/l}$), microscopic hematuria, proteinuria (8 g/g) and normal serum complement levels. ANCA testing was positive for anti-MPO antibodies (100AU/ml), anti-GBM was also positive (544U/ml).

Renal ultrasound showed normal-sized kidneys measuring 11 cm in the long axis with good corticomedullary differentiation.

CT-scan showed no diffuse alveolar hemorrhage.

Renal biopsy confirmed crescentic glomerulonephritis. Interstitial fibrosis and tubular atrophy were noted in 25-50% of the renal parenchyma. Tubular necrosis was also evident. Immunofluorescence demonstrated global linear deposits of IgG, C3, Kappa, and Lambda in glomeruli. Additionally, focal granular deposits of C1q, C3, and IgM were observed. Notably, extra-glomerular focal granular deposits of IgG and C3 were present in peritubular areas.

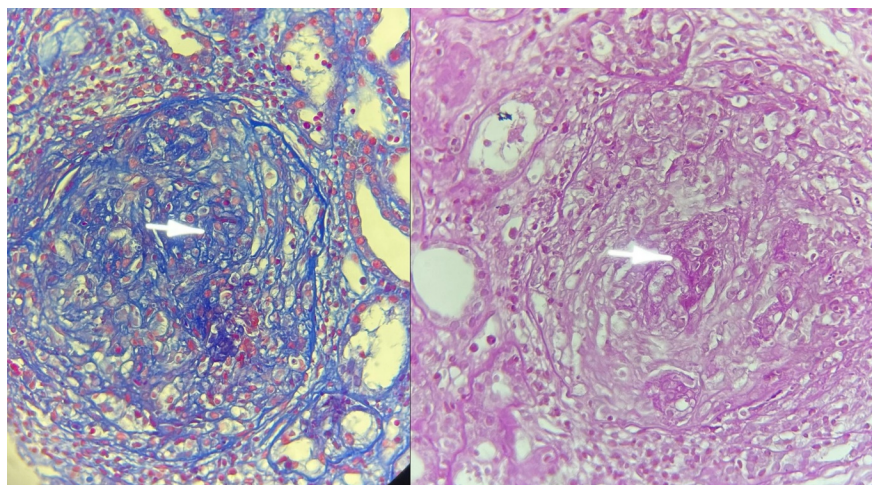

Figure 1: Kidney biopsy microscopy image.

Kidney biopsy microscopy photo of Case 1 showing a glomerulus with extracapillary hypercellularity forming circumferential cellular crescents with rupture of Bowman's capsule and retracted flocculus.

Treatment :

The patient was initiated on high-dose glucocorticoids and cyclophosphamide for induction therapy. A renal replacement therapy was initiated at presentation. The patient was treated with TMP/SMX to lower the infectious risk.

Follow-Up:

Regular follow-up appointments were scheduled to monitor disease activity, adjust immunosuppressive therapy, and address potential complications. After an 8 month follow-up, the patient's clinical course was marked by the onset of end-stage chronic kidney disease and initiation of dialysis.

Case 2 :

A 52-year-old female with a history of chronic sinusitis presented with elevated serum creatinine levels. She had no previous history of autoimmune diseases or notable family medical history. Physical examination revealed no respiratory symptoms or hemoptysis. Laboratory investigations indicated renal involvement.

Investigations:

Laboratory tests revealed elevated serum creatinine (1361 $\mu\text{mol/l}$) and normal serum complement levels. ANCA testing was positive for anti-PR3 antibodies (50AU/ml). anti-GBM was also positive.

Renal biopsy confirmed crescentic glomerulonephritis. Interstitial fibrosis and tubular atrophy were noted in 25-50% of the renal parenchyma. Immunofluorescence showed focal granular deposits of IgG/IgM and fibrinogen.

Treatment and Outcome:

The patient was also initiated on high-dose glucocorticoids and cyclophosphamide for induction therapy, followed by maintenance with azathioprine. Additionally, renal replacement therapy was initiated temporarily. The patient was also treated with TMP/SMX to lower the infectious risk.

Follow-Up:

Regular follow-up appointments were scheduled to monitor disease activity, adjust immunosuppressive therapy, and address potential complications. After a 2 years follow up, The patient's clinical course was marked by the onset of end-stage chronic kidney disease and initiation of dialysis.

Discussion :

The double-positive ANCA and anti-glomerular basement membrane (GBM) antibody-associated vasculitis is a rare entity of systemic vasculitis characterized by the presence of both ANCA and anti-GBM antibodies [1]. Double positive patients (DPPs) display a mixed phenotype in term of clinical, biological, and therapeutics aspects.

The incidence of double-positive ANCA/anti-GBM vasculitis is estimated at 0.6 cases per million inhabitants [1,2].

The usual age of onset in patients with AAV and anti-GBM overlap is later in life consistent with the demographic profile of ANCA-associated vasculitis (AAV) [2,3].

The sex ratio of patients with double-positive vasculitis appears to be close to 1, indicating a nearly equal distribution between genders [4].

It is noteworthy that myeloperoxidase (MPO)-ANCA antibodies are more prevalent than proteinase 3 (PR3)-ANCA antibodies in DPPs [2].

The first and second patients in our study were positive for P-ANCA and C-ANCA, respectively.

However, Rare cases of triple positivity, involving anti-glomerular basement membrane (anti-GBM), anti-myeloperoxidase (anti-MPO), and anti-proteinase 3 (PR3) antibodies, have been reported [2].

It is evident that the two populations of antibodies associated with these conditions exhibit antigenic distinctiveness. This distinction arises from the specific molecular structures and characteristics inherent to each antibody type.

ANCA primarily recognizes antigens present in the cytoplasm of neutrophils, such as proteinase 3 (PR3) or myeloperoxidase (MPO) [5]. On the other hand, anti-GBM antibodies target epitopes within the glomerular basement membrane [6].

The antigenic dissimilarity is further underscored by the diverse clinical manifestations associated with these antibodies. ANCA-associated vasculitis (AAV) often involves small vessel inflammation, affecting various organs like the kidneys and lungs [7]. In contrast, anti-GBM antibody-associated diseases, such as Goodpasture's syndrome, predominantly manifest as glomerulonephritis and pulmonary hemorrhage [6].

However, a recent study showed possible implication of intermolecular epitope spreading in the production of anti-glomerular basement membrane antibody in anti-neutrophil cytoplasmic antibody-associated vasculitis [8].

In contrast to anti-GBM patients , DPPs are characterized by multiple organ involvement .Signs involving the ear, nose, and throat , ophthalmological, neurological, articular, and cutaneous manifestations can be observed [9-12] .

Our first patient presented inflammatory arthralgia affecting the small joints of the hands while the second one presented chronic sinusitis typical of the GPA (Granulomatosis with polayngeitis)

Renal involvement in DPPs is similar to their single-positive counterparts presenting with rapidly progressive glomerulonephritis [1,9,12] . Serum creatinine levels in double-positive disease are higher than in either anti-GBM disease or AAV alone [2,4].

Our patients presented with high creatinine levels (1043 and 1361 μ mol/l)

Also , Many studies have showed that DPPs need of dialysis is more important than single positive patients [2,4,12].

Our 2 patients required renal replacement therapy at presentation.

Moreover , the frequency of pulmonary involvement ,represented in Intra-alveolar hemorrhage, is comparable to that of patients with circulating anti-GBM antibodies realizing a typical pulmonary renal syndrome [4.13] . As early as 2003, Levy et al. have reported intra-alveolar hemorrhage in 44% of cases [14].

The histological findings in patients with double-positive vasculitis (DPPs) can vary but often include features indicative of both anti-glomerular basement membrane (anti-GBM) disease and ANCA-associated vasculitis (AAV) represented in crescentic glomerulonephritis .

In a study involving fifty four DPPs and anti GBM simple positive patients that underwent renal biopsy , McAdoo and al [4] observed no difference in the proportion of crescentic glomeruli between the 2 groups but a tendency for more sclerotic glomeruli in DPPs and a higher degree of interstitial fibrosis and tubular atrophy .

Immunofluorescence identifies linear deposits of IgG and/or C3 in 75 to 80% of cases. The absence of deposits (pauci-immune) was found in only 5 to 8% of cases [1,4,12] .

This findings correlates with our two reported cases .

Management of DDPs is similar to single positive patients with the initiation on high-dose glucocorticoids associated to cyclophosphamide and plasmatic exchanges (PE).

The PEXIVAS study had questioned the use of PE in patients with ANCA-associated vasculitis. However, considering the severity of renal involvement and other extra-renal manifestations in double-positive patients, the potential benefit of plasma exchanges should be reconsidered. [19]

As for rituximab, it has been rarely used in Double Positive Patients (DPPs). A case report by Taam et al. demonstrated an improvement in renal function and a negativization of Anti-MBG and ANCA levels after the administration of grams of rituximab at a 15-day interval. [18]

In term of prognosis , many studies have delved into the outcomes of individuals with dual positivity, yielding conflicting results. Some investigations have suggested favorable prognosis compared to their counterparts with single-positive anti-GBM disease [15,16] . Conversely, other research has posited that those who are double positive may face outcomes on par with or even worse than single-positive patients [10,17] .

A significant constraint in those studies is the relatively modest sample sizes in many of these investigations . The statistical power of such studies may be compromised due to this limitation, making it challenging to draw definitive conclusions from the findings. Moreover, the heterogeneity in disease severity at the time of presentation further complicates the interpretation of results. Instances where the percentage of patients dependent on dialysis at the point of diagnosis spans from 0% to 100% highlight the variability in the clinical spectrum of these cases [4] .

Conclusion :

Double positive vasculitis characterized by the coexistence of Anti-GBM and MPO-ANCA exhibit clinical manifestations similar to their single positive counterparts dominated by rapidly progressive glomerulonephritis . The existing body of literature on double-positive cases presents a mosaic of findings, reflecting the challenges and complexities inherent in studying a relatively rare and heterogeneous condition. The conflicting nature of the outcomes underscores the need for more extensive studies to unravel the intricacies surrounding dual positive vasculitis.

References :

- R. Philip, A. Dumont, B. Le Mauff, M. Martinet, N. Martin Silva, H. de Boysson, T. Lobbedez, A. Aouba, S. Deshayes, Vascularites double-positives ANCA et anti-MBG : mise au point sur les spécificités cliniques et thérapeutiques et comparaison aux deux vascularites éponymes, *La Revue de Médecine Interne*, Volume 41, Issue 1, 2020, Pages 21-26, ISSN 0248-8663, <https://doi.org/10.1016/j.revmed.2019.10.334>.
2. Rutgers A, Slot M, van Paassen P, van Breda Vriesman P, Heeringa P, Tervaert JW. Coexistence of anti-glomerular basement membrane antibodies and myeloperoxidase-ANCAs in crescentic glomerulonephritis. *Am J Kidney Dis*. 2005 Aug;46(2):253-62. <https://doi.org/10.1053/j.ajkd.2005.05.003>
3. Hu X, Shen C, Meng T, Ooi JD, Eggenhuizen PJ, Zhou Y-o, Luo H, Chen J-b, Lin W, Gong Y, Xiong Q, Xu J, Liu N, Xiao X, Tang R and Zhong Y (2022) Clinical features and prognosis of MPO-ANCA and antiGBM double-seropositive patients. *Front. Immunol*. 13:991469. <https://doi.org/10.3389/fimmu.2022.991469>
4. McAdoo SP, Tanna A, Hrušková Z, Holm L, Weiner M, Arulkumaran N, Kang A, Satrapová V, Levy J, Ohlsson S, Tesar V, Segelmark M, Pusey CD. Patients double-seropositive for ANCA and anti-GBM antibodies have varied renal survival, frequency of relapse, and outcomes compared to single-seropositive patients. *Kidney Int*. 2017 Sep;92(3):693-702. doi: 10.1016/j.kint.2017.03.014. Epub 2017 May 12.
5. Kitching AR, Anders HJ, Basu N, Brouwer E, Gordon J, Jayne DR, Kullman J, Lyons PA, Merkel PA, Savage COS, Specks U, Kain R. ANCA-associated vasculitis. *Nat Rev Dis Primers*. 2020 Aug 27;6(1):71. doi: 10.1038/s41572-020-0204-y.
6. Gulati K, McAdoo SP. Anti-Glomerular Basement Membrane Disease. *Rheum Dis Clin North Am*. 2018 Nov;44(4):651-673. doi: 10.1016/j.rdc.2018.06.011 . Epub 2018 Sep 7.
7. Geetha D, Jefferson JA. ANCA-associated vasculitis: Core curriculum 2020. *Am J Kidney Dis* (2020) 75(1):124–37. doi: 10.1053/j.ajkd.2019.04.031
8. Nishibata Y, Nonokawa M, Tamura Y, Higashi R, Suzuki K, Hayashi H, et al. Possible implication of intermolecular epitope spreading in the production of antiglomerular basement membrane antibody in anti-neutrophil cytoplasmic antibody-associated vasculitis. *Clin Exp Rheumatol* (2022) 40(4):691–704. doi: 10.21203/rs.3.rs-322082/v1
9. Srivastava A, Rao GK, Segal PE, Shah M, Geetha D. Characteristics and outcome of crescentic glomerulonephritis in patients with both antineutrophil cytoplasmic antibody and anti-glomerular basement membrane antibody. *Clin Rheumatol* (2013) 32(9):1317–22. doi: 10.1007/s10067-013-2268-5
10. Lindic J, Vizjak A, Ferluga D, Kovac D, Ales A, Kveder R, Ponikvar R, Bren A. Clinical outcome of patients with coexistent antineutrophil cytoplasmic antibodies and antibodies against glomerular basement membrane. *Ther Apher Dial*. 2009 Aug;13(4):278-81. doi: 10.1111/j.1744-9987.2009.00724.x.
11. Hellmark T, Niles JL, Collins AB, McCluskey RT, Brunmark C. Comparison of anti-GBM antibodies in sera with or without ANCA. *J Am Soc Nephrol*. 1997 Mar;8(3):376-85. doi: 10.1681/ASN.V83376.
12. Zhao J, Yang R, Cui Z, Chen M, Zhao MH, Wang HY. Characteristics and outcome of Chinese patients with both antineutrophil cytoplasmic antibody and antiglomerular basement membrane antibodies. *Nephron Clin Pract*. 2007;107(2):c56-62. doi: 10.1159/000107803. Epub 2007 Sep 5.

13. Cui Z, Zhao J, Jia XY, Zhu SN, Zhao MH. Clinical features and outcomes of anti-glomerular basement membrane disease in older patients. *Am J Kidney Dis.* 2011 Apr;57(4):575-82. doi: 10.1053/j.ajkd.2010.09.022. Epub 2010 Dec 18.
14. Levy JB, Hammad T, Coulthart A, Dougan T, Pusey CD. Clinical features and outcome of patients with both ANCA and anti-GBM antibodies. *Kidney Int.* 2004 Oct;66(4):1535-40. doi: 10.1111/j.1523-1755.2004.00917.x.
15. Jayne DR, Marshall PD, Jones SJ, Lockwood CM. Autoantibodies to GBM and neutrophil cytoplasm in rapidly progressive glomerulonephritis. *Kidney Int.* 1990 Mar;37(3):965-70. doi: 10.1038/ki.1990.72.
16. Segelmark M, Hellmark T, Wieslander J. The prognostic significance in Goodpasture's disease of specificity, titre and affinity of anti-glomerular-basement-membrane antibodies. *Nephron Clin Pract.* 2003;94(3):c59-68. doi: 10.1159/000072022.
17. Weber MF, Andrassy K, Pullig O, Koderisch J, Netzer K. Antineutrophil-cytoplasmic antibodies and antiglomerular basement membrane antibodies in Goodpasture's syndrome and in Wegener's granulomatosis. *J Am Soc Nephrol.* 1992 Jan;2(7):1227-34. doi: 10.1681/ASN.V271227.
18. Z. Taaam, M. Benabdelhak, I. Haddiya, Y. Bentata, L'usage du rituximab dans la vascularite double-positive ANCA et anti-MBG : à propos d'un cas, *Néphrologie & Thérapeutique*, Volume 18, Issue 5, 2022, Pages 410-411, ISSN 1769-7255, <https://doi.org/10.1016/j.nephro.2022.07.363>.
19. Walsh M, Merkel PA, Peh CA, Szpirt WM, Puéchal X, Fujimoto S, Hawley CM, Khalidi N, Floßmann O, Wald R, Girard LP, Levin A, Gregorini G, Harper L, Clark WF, Pagnoux C, Specks U, Smyth L, Tesar V, Ito-Ihara T, de Zoysa JR, Szczeklik W, Flores-Suárez LF, Carette S, Guillevin L, Pusey CD, Casian AL, Brezina B, Mazzetti A, McAlear CA, Broadhurst E, Reidlinger D, Mehta S, Ives N, Jayne DRW; PEXIVAS Investigators. Plasma Exchange and Glucocorticoids in Severe ANCA-Associated Vasculitis. *N Engl J Med.* 2020 Feb 13;382(7):622-631. doi: 10.1056/NEJMoa1803537.