Necrolytic Acral Erythema associated with hypothyroidism in Hepatitis C virus seronegative patient.

Ihsan Baroudi<sup>1</sup>, Ola Alakhras<sup>1</sup>, Alaa Alkasem <sup>1</sup>, and Thaer Douri<sup>2</sup>

November 15, 2022

## Abstract

Necrolytic Acral Erythema (NAE) is a rare cutaneous sign for hepatitis C virus, which generally presents as circumscribed keratotic plaques on the extremities. Many studies reported NAE in the absence of HCV. This case presents a female diagnosed with NAE and hypothyroidism in the absence of HCV infection.

## Hosted file

manuscript-2.docx available at https://authorea.com/users/522685/articles/595049-necrolytic-acral-erythema-associated-with-hypothyroidism-in-hepatitis-c-virus-seronegative-patient



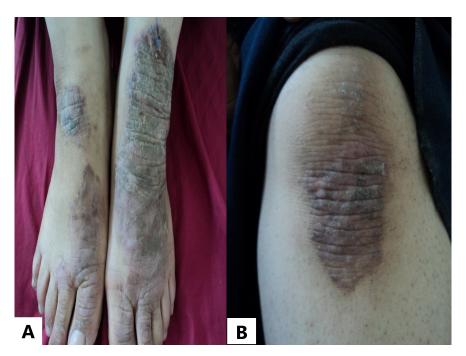

<sup>&</sup>lt;sup>1</sup>University of Hama College of Human Medicine

<sup>&</sup>lt;sup>2</sup>Al Assad University Hospital

