## Haemophagocytic lymphohistiocytosis and acute myeloid leukaemia. A case report

Rova Malala Fandresena Randrianarisoa<sup>1</sup>, Ny Ony Andrianandrasana<sup>1</sup>, Marie Rahantamalala<sup>1</sup>, Hanta Marie Danielle Vololontiana<sup>1</sup>, and Florine Rafaramino<sup>2</sup>

March 1, 2023

## Abstract

We report a case of haemophagocytic lymphohisticytosis associated with acute myeloid leukaemia. The usual etiologies of haemophagocytic lymphohisticytosis, including viral infections, were negative. Haemophagocytic lymphohisticytosis secondary to acute myeloid leukaemia is often underestimated and undiagnosed. Haemophagocytic lymphohisticytosis may be masked by the tumour process, often making the diagnosis difficult.

## Hosted file

Manuscrit.docx available at https://authorea.com/users/388679/articles/586208-haemophagocytic-lymphohistiocytosis-and-acute-myeloid-leukaemia-a-case-report

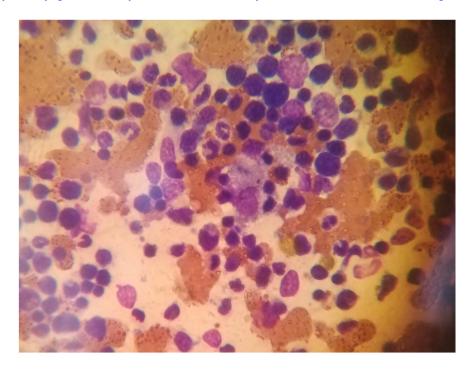

<sup>&</sup>lt;sup>1</sup>University of Antananarivo Faculty of Medicine

<sup>&</sup>lt;sup>2</sup>University of Antananarivo