Acute ST-Elevation Myocardial Infarction (STEMI) in Patient with Severe Uncontrolled Hyperthyroidism Complicated by Thyroid Storm.

Khaled Al Khodari¹, Raad Alhaj Tahtouh ¹, Tahir Hamid¹, and Mouaz Al Khodari ²

February 22, 2024

Abstract

A 40-year-old patient with a known case of uncontrolled hyperthyroidism was admitted secondary to acute ST-segment elevation myocardial infarction and thyroid storm. Acute medical therapy was started followed by a coronary angiogram because he developed signs of heart failure. There were no complications, and he was discharged in stable condition.

Hosted file

Manuscript.docx available at https://authorea.com/users/490230/articles/580852-acute-st-elevation-myocardial-infarction-stemi-in-patient-with-severe-uncontrolled-hyperthyroidism-complicated-by-thyroid-storm

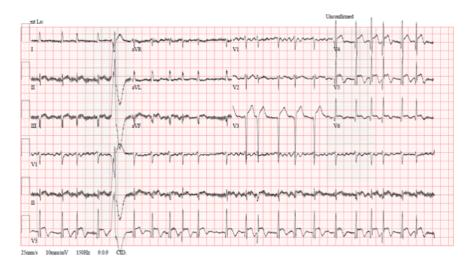

¹Hamad Medical Corporation

²Syrian Private University Faculty of Medicine

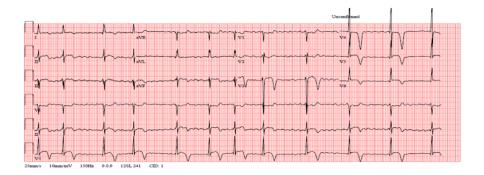

Hosted file

 $\label{lem:video.1A.avi} $$ available at $$ $$ https://authorea.com/users/490230/articles/580852-acute-st-elevation-myocardial-infarction-stemi-in-patient-with-severe-uncontrolled-hyperthyroidism-complicated-by-thyroid-storm$

Hosted file

 $\label{lem:video.1B.avi} Video.1B.avi \quad available \quad at \quad \text{https://authorea.com/users/490230/articles/580852-acutest-elevation-myocardial-infarction-stemi-in-patient-with-severe-uncontrolled-hyperthyroidism-complicated-by-thyroid-storm$