Long-term result of 125 I seed brachytherapy for pediatric desmoid tumor in the head and neck

Yi-Wei Zhong¹, Xiao-Ming Lyu¹, Yan Shi¹, Chuan-Bin Guo¹, Jian-Guo Zhang¹, and Lei Zheng¹

¹Peking University Hospital of Stomatology

July 14, 2022

Abstract

Background: Desmoid tumor (DT) is rare and challenging, often affects head neck (HN) region in children, and its appropriate treatments are under discussed. This study aimed to retrospectively evaluate long-term effectiveness and safety of 125 I seed brachytherapy for pediatric DT in HN. Procedure: Seven pediatric patients with median age of 3 years old suffered from DT in HN treated with 125 I brachytherapy from January 2008 to June 2018 were included. Among which, 5 underwent sole brachytherapy and the others combined with surgery under a prescription doses ranging from 10 000 cGy to 12 000 cGy. The rate of local control (LC), complete response (CR) and partial response (PR) were calculated after evaluation by radiological and pathological means. The radiation-associated toxicities were also evaluated Results: The LC rate was 7/7 during the follow-up time ranging from 43 to 135 months and with a mean of 57 months. No recurrent lesion was found in the patients receiving surgery combined with brachytherapy. In patients treated with sole brachytherapy, the radiological PR rate and CR rate were 4/5 and 1/5, respectively. In those reaching radiological PR, 3/4 were pathological CR. Slight acute radiation-associated toxicities were acute toxicity was observed. Conclusion: 125 I brachytherapy is effective and safe in the management of pediatric DT in HN as sole modality or combined with surgery in long term.

1 Introduction

Desmoid tumor (DT), also known as aggressive fibromatosis, is a rare intermediate fibroblastic neoplasm derived from mesenchymal tissues with an annual incidence of approximately 2 to 4 per million per year, and two peaks of age 6-15 years and age 40 years¹. Locally infiltrative growth is the nature of DT, and a threat to the vital structure around the tumor. Especially for cranial nerve s (e.g., the facial nerve), critical vessel (e.g., internal carotid artery and internal jugular vein) and organ (e.g., salivary gland and maxillofacial bone) in the head neck (HN) region, which accounts for 7-15% of all the DT, and higher in the pediatric population (26-33%) than the adult $(7-9\%)^{2-4}$, DT would cause severe morbidity.

Observation was advocated as the first treatment for DT by the guideline of National Comprehensive Cancer Network $(NCCN)^5$ and the Desmoid Tumor Working Group ⁶ under the consideration of the spontaneous regression. However, interventions are unavoidable for the relatively low spontaneous regression rate^{7,8} and potential risk for further adjacent vital tissue destruction and affecting growth by progression.

Complete resection is often the primary intervention for most DT other than those in HN of pediatric patients for the difficulty to get negative margin, and the demand of aesthetic and function⁹. Chemotherapy, radiotherapy or medical therapy can be performed as supplementary treatment with positive margin after surgery, or sole therapy, in the HN region^{6,9,10}. Among which, the use of radiotherapy is limited in children due to the long-term complication and toxic effects caused by external beam radiation therapy such as secondary cancers and growth retardation of craniofacial bone^{9,10}.

However, brachytherapy, the minimally invasive radiation method with strength of minimizing the growth retardation or second primary cancer in children¹¹, has the potential to offer selection of either supplementary or definitive method for pediatric DT in HN, while long term follow-up outcome is requested.

Therefore, this study attempted to retrospectively evaluate the long-term effectiveness and safety of 125 I seed brachytherapy for pediatric DT in HN.

2 Materials and methods

2.1 Patients

Under the guidance of the Ethics Committee of Peking University School and Hospital of Stomatology, 7 pediatric patients with DT in HN treated with 125 I seed brachytherapy from January 2008 to June 2018 in the Peking University School of Stomatology were included in this study. All the pediatric patients' guardians signed their informed consents, which were well documented. Among the included patients, 4 were male and 3 were female. The median age was 3 years old, ranging from 3 to 8 years old. The median of maximum diameter of the primary tumor was 6.0 cm, ranging from 2.5 to 10.0 cm. The median follow-up time was 57 months, ranging from 43 to 135 months. The site tumor involved including 4 at the parapharyngeal region and 3 at the skull base region. The detailed patients' characteristics were listed in Table 1. The R stage was classified as R0 with microscopically negative margin according to the surgeon but microscopically positive margin, and R2 with macroscopically positive margin.

2.2 Treatment

After evaluation by an experienced medical group, 4 to 6 weeks before brachytherapy, 2 patients underwent surgery with R2 margin for vital organ preservation, and 1 to 2 weeks before brachytherapy, biopsies were performed on the other five patients with tumors invading the critical structures in HN, such as skull base, facial nerves and any other vital nerves or vessels. The pathological specimens were examined and diagnosed by two centers with expert pathologists in consensus. Then the computed tomography (CT) scanning of the HN with a slice thickness of 0.75 mm, tube voltage of 120 kV, and tube current of 225–300 mA was performed on all patients using a GE Optima CT680 scanner. Then all the Digital Imaging and Communications in Medicine (DICOM) data were transferred into a brachytherapy treatment planning system (BTPS, Beijing Atom and High Technique Industries). Referring to the tumor boundary based on the magnetic resonance imaging (MRI), the planning target volume (PTV) were contoured by extending the gross tumor volume (GTV) with a distance of 0.5 to 1.0 cm in the BTPS based on CT imaging. The prescription doses were set from 10 000 cGy to 12 000 cGy according to the size, subsite and the tolerance doses of the adjacent vital structures, with a median of 12 000 cGy, in the BTPS, using the ¹²⁵I seeds with a surface radioactivity of 18.5 MBq per seed (type 6711, t1/2, 59.4 days, Beijing Atom and High Technique Industries, Beijing, China).

Three-dimensional printed individual templates¹² along with intraoperative CT or a far-infrared navigation guidance system (iPlan 3.0, Brainlab, Feldkirchen, Germany) were used to assist the ¹²⁵I seeds distribution. Then the ¹²⁵I brachytherapy were performed under general anesthesia according to the previous design. Finally, the post-implant dosimetry parameters were calculated based on the post-implant CT by BTPS (Figure 1).

2.3 Follow-up

Patients received physical examination, CT and (or) MR every two months in the first half year, and every three or six months thereafter, and core-needle biopsy when confirmation for tumor response was needed. The safety were evaluated with radiation-relevant toxicities according to the Radiation Therapy Oncology Group (RTOG) grading system¹³. The effectiveness was evaluated with local control (LC) rate. And LC were defined as the absence of tumor after surgery combined with brachytherapy, or complete response (CR) and partial response (PR) according to the Response Evaluation Criteria in Solid Tumors (RECIST), version 1.1¹⁴ after sole brachytherapy.

3 Results

3.1 Post-implant dosimetry

The mean \pm standard deviation of post-implant D₉₀ (the doses delivered to 90% of the target volume) of the patients was 115.1 \pm 19.9 Gy, and higher than the prescribed dose for each patient. The V₁₀₀ (the percentage of target volume that receives at least 100% of the prescribed dose) was more than 85% for every patient with a median of 94.5% ranging from 87.7 to 96.1, and the mean \pm standard deviation of V₁₅₀ (the percentage of target volume that receives at least 150% of the prescribed dose) was 50.2% \pm 11.7%.

3.2 Local control

During the follow-up, the local control rate was 7/7. No recurrent lesion was found in the patients undergoing surgery combined with brachytherapy. In patients treated with sole brachytherapy, 4/5 were radiological partial response and 1/5 was radiological complete response. In those reaching radiological partial response, 3/4 were pathological complete response. Among all 5 patients undergoing sole brachytherapy, local control condition was also described as the changes of tumor maximum diameter, MR signal evaluation and pathological examination by core-needle aspiration as follow.

3.2.1 Tumor maximum diameter

There was only one lesion in every patient. And the tumor maximum diameter at first visit, 2 months' follow-up, 6 months' follow-up and last follow-up were demonstrated in Figure 2. All the lesions were stable at the first follow-up, and reached partial regression or complete regression at 6 months' follow-up (Figure 3).

3.2.2 MR signal evaluation

Of the patients treated with sole brachytherapy, 3/5 underwent MR examination before and after the brachytherapy. The MR were performed no more than 1 month before the pre-operative or post-operative biopsy. All lesions presented hyper-intense compared with muscle in the pre-operative T2 weighted images, and 2 lesions turned to hypo-intense and 1 lesion turned to isointense compared with muscle in the post-operative T2 weighted images (Figure 4).

3.2.3 Core-needle aspiration

Pathological examination by core-needle aspiration was performed on 3/4 of the lesion reaching partial regression, and specimens from at least five spots in the radiological tumor volume were taken under the guidance of the far-infrared navigation guidance system mentioned before. No tumor cell was found in all the specimens (Figure 5). Thus, all the patients receiving core-needle aspiration were regarded as pathological complete regression.

3.3 Side effects or toxicity

No operative complication such as cerebrospinal fluid leakage, hematoma or infection was observed. Radiation related acute toxicity, including dry desquamation, edema and erythema on skin were observed in all the patients, while 6/7 were classified as RTOG grade 1 and 1/7 was classified as RTOG grade 2, and no RTOG grade 3 or 4 toxicity were observed. None experienced late toxicity. Notably, no radiation related growth retardation and secondary cancer were observed.

4 Discussion

Desmoid tumor is a rare intermediate tumor characterized by infiltrative growth and a tendency to local recurrence⁶, with an annual incidence of approximately 2 to 4 per million per year, and two peaks of age 6-15 years and age 40 years¹. Infiltrative growth is a threat to the vital structure around the tumor, especially in the HN, which accounts for 7-15% of all the DT, and higher in the pediatric population (26-33%) than the adult $(7-9\%)^{2-4}$. The treatment was challenging in the pediatric DT in HN, for the stronger demand of organ and tissue preservation than those of adults and limit of treatment modality ⁹. Although the treatment

varied, in recent years, the strategy of the treatment changed in the trend from surgery and radiotherapy to conservative methods, with the development of targeted therapy and knowledge to the nature of DT^6 . But for DT in HN of pediatric population, the treatment modalities used now are not satisfactory.

Observation, also described as "wait and see" approach, was proved reasonable for the indolent nature of DT, with evidence of stabilization and even regression in the absence of therapy ¹⁵. Since 2020, observation had been listed as first-line management, while both NCCN guideline and Desmoid Tumor Working Group stressed that initial observation was only recommended for cases not causing morbid even if progressed ⁵⁻⁷. With the threat to functional or cosmetic preservation from progression, observation was only suitable for small DT in HN, which would often be managed by surgeons with complete resection at first. The condition for choosing observation is strict in HN, as all cases in this study underwent intervention and none took observation for organ preservation.

Complete resection with clear margin used to be regarded as mainstay treatment before 2000, and the 5-years local control rate were up to 80% according to several retrospective study¹⁶. While in the region of HN, the local control rate declined to between 24 and $70\%^{17}$. And for pediatric patient involved HN, a systematic review demonstrated a 27.2% recurrence rate of 125 patients treated with surgery in reports from 1982 to 2015. However, the pursue of complete resection or at least R1 margin, which was regarded acceptable¹⁸, at price of excessive long-term functional or cosmetic sequelae was not recommended in tumors located at HN of pediatric population⁹. Therefore, sole surgery have been abandoned as a choice for most DT in the HN⁵. And in this study, patient with R2 margin after surgery were treated supplementarily with brachytherapy for local control.

External beam radiotherapy was considered to be either sole modality for inoperative cases of DT or complementary therapy for resectable ones, and the latter was regarded as better solution than sole surgery by a review of 22 articles¹⁹. However, while considering on pediatric population, the long-term sequelae and adverse effects of external beam radiation exposure in children, such as secondary malignancy and inhibition of the cranial-facial bone, caused the limited use of radiotherapy on pediatric DT^{20-22} . Besides, efficacy of radiotherapy on pediatric DT was uncertain according to a study reporting 10 out of 13 children recurrent and 3 out of 13 dead²³.

Medical therapy including anti-hormonal therapies, non-steroidal anti-inflammatory drugs (NSAIDs), chemotherapy and tyrosine kinase inhibitors (TKIs) was another way the clinicians turned to⁶. Anti-hormonal agents such as tamoxifen or toremifene, along with or without NSAIDs were reported retrospectively effective²⁴. However, a phase II study in pediatric population using tamoxifen²⁵ showed limit activity for an progression free rate of 36%, and notable safety problem with 40% females developing ovarian cysts. Chemotherapy including a "low-dose" regimen with methotrexate plus vinblastine or vinorelbine, was evaluated and proved well efficacy and acceptable toxicity ⁶. Tyrosine kinase inhibitors seemed hopeful with progression-free survival ranging from 59% to 89% and low toxicity according to several phase II and III studies ²⁶. Therefore, chemotherapy and Tyrosine kinase inhibitors were advocated as active treatments^{5,6}. But meanwhile, there was still a need for a back-up therapy since the effectiveness of tyrosine kinase inhibitors might related to certain genome type ²⁷, and also a solution for relapse from medical therapy.

Brachytherapy is a minimally invasive radiotherapy modality with high local dose while sparing surrounding normal tissues²⁸. Late radiation induced toxicity complications like growth retardation and second primary malignancies, with a strong relation to a dose-volume effect, can be kept to a minimum by the brachytherapy for its smaller target volume than external beam radiotherapy¹¹. Previous studies in our department had reported the application of brachytherapy on pediatric population in HN, and showed good effectiveness and safety²⁹⁻³¹. Besides, the study on pediatric survivors with parotid gland carcinoma after brachytherapy showed mild affection on the mandible growth³². The use of brachytherapy on DT in adult had also been reported with well local control^{33,34}. However, the application of brachytherapy on pediatric DT in HN remained unclear, with long term effectiveness and safety needing to be reported.

In this study, during the long-term follow-up time, it was inspiring that no recurrence was observed. In spite

of the limit of the amount of cases, we could still concluded that brachytherapy as an effective method for pediatric DT in HN for many other evidence we collected. There were several methods the Desmoid Tumor Working Group recommended for assessment of treatment effect⁶. And we adopted the dimensional criteria, MR signal, and the gold standard, core-needle aspiration.

All the lesions in this study reach partial regression six month visit after brachytherapy, with dimensional change evaluated using CT or MR. Although CT examination was advised for measurement on dimensional change according to the Desmoid Tumor Working Group⁶ and NCCN guideline⁵, the¹²⁵I seeds would affect the observation on the tumor outline on CT with radiological artifact. As an alternative, clinicians will measure the cluster volume of ¹²⁵I seeds and a general volumetric shrinkage tendency indirectly showed the shrinkage of tumor volume ³⁵. However, that was not a common parameter to use for comparison with other studies. Another alternative was measurement using MR, with artifact still but would not affect the measurement, because the¹²⁵I seeds showed as small black area. But as for children, the time consuming on MR examination was a problem for their weak obedience ability and often needed sleeping pill. Therefore, in this study, we still used CT as an assessment on tumor diameter change, and accomplished with other methods.

Changes in T2 weighed intensity signal of MR image is useful for evaluation on activity of DT, because low T2 weighed signal corresponds to relatively lower cellularity and higher collagen content^{6,36}. In this study, all cases with preoperative and postoperative MR showed clearly reduction in T2 weighed intensity signal. The change in T2 weighed signal can be evaluated even though artifact existed after brachytherapy, and therefore can be added as an ancillary criteria for treatment evaluation, following the diameter change. However, the acquisition of MR from children still remained difficult. And to ensure the treatment effect, some cases in this study underwent core-needle aspiration for pathological examination, and no tumor cell was found, which further confirmed the result concluded from change of T2 weighed signal and diameters.

All children in this study experienced mild acute side effects after brachytherapy (RTOG1-2), and no late or severe toxicity (RTOG 3–4) or second primary cancer were observed. Besides, except for cases already had massive bone defect before therapy, no growth retardation was observed. Based on the long-term follow-up, the safety of brachytherapy could be shown as only mild and short-term toxicity was observed and no severe or late radiation induced toxicity complications occurred.

However, as discussed above, since the relatively indolent nature of DT, more conservative method should be considered firstly, such as TKIs or observation if suitable, and then aggressive method like surgery and brachytherapy if needed and possible. Brachytherapy could be turned to for unresectable lesion with looming unacceptable destruction, or as a salvage after failure of the former treatments, or a combination with them as an potential alternative for external-beam radiation in pediatric DT in HN.

Even though DT is rare, the number of cases in this study is still obviously limited, while more cases reported was expected. Besides, the data of toxicity evaluation is limited also because of the small sample size.

5 Conclusion

¹²⁵I Brachytherapy is effective and safe as sole modality or combined with surgery, for pediatric desmoid tumor in the head and neck region proven by multi-dimensional evaluation, and can be adopted as an alternative therapy in certain situation.

6 Conflict of Interest statement

None.

7 Acknowledgements

None.

References

1. Meazza C, Bisogno G, Gronchi A, et al. Aggressive fibromatosis in children and adolescents: the Italian experience. *Cancer.* Jan 1 2010;116(1):233-240.

2. Paul A, Blouin MJ, Minard-Colin V, et al. Desmoid-type fibromatosis of the head and neck in children: A changing situation. *Int J Pediatr Otorhinolaryngol.* Aug 2019;123:33-37.

3. Sparber-Sauer M, Seitz G, von Kalle T, et al. Systemic therapy of aggressive fibromatosis in children and adolescents: Report of the Cooperative Weichteilsarkom Studiengruppe (CWS). *Pediatr Blood Cancer*. May 2018;65(5):e26943.

4. Salas S, Dufresne A, Bui B, et al. Prognostic factors influencing progression-free survival determined from a series of sporadic desmoid tumors: a wait-and-see policy according to tumor presentation. J Clin Oncol. Sep 10 2011;29(26):3553-3558.

5. von Mehren M, Kane JM, Bui MM, et al. NCCN Guidelines Insights: Soft Tissue Sarcoma, Version 1.2021. J Natl Compr Canc Netw. Dec 2 2020;18(12):1604-1612.

6. Desmoid Tumor Working G. The management of desmoid tumours: A joint global consensus-based guideline approach for adult and paediatric patients. *Eur J Cancer.* Mar 2020;127:96-107.

7. Gounder MM, Mahoney MR, Van Tine BA, et al. Sorafenib for Advanced and Refractory Desmoid Tumors. N Engl J Med. Dec 20 2018;379(25):2417-2428.

8. Colombo C, Miceli R, Le Pechoux C, et al. Sporadic extra abdominal wall desmoid-type fibromatosis: surgical resection can be safely limited to a minority of patients. *Eur J Cancer.* Jan 2015;51(2):186-192.

9. Zhao CX, Dombrowski ND, Perez-Atayde AR, et al. Desmoid tumors of the head and neck in the pediatric population: Has anything changed? Int J Pediatr Otorhinolaryngol. Jan 2021;140:110511.

10. Ratan R, Roland CL, Bishop AJ. Desmoid Fibromatosis: Management in an Era of Increasing Options. *Curr Oncol Rep.* Mar 14 2021;23(4):41.

11. Martinez-Monge R, Cambeiro M, San-Julian M, Sierrasesumaga L. Use of brachytherapy in children with cancer: the search for an uncomplicated cure. *Lancet Oncol.* Feb 2006;7(2):157-166.

12. Huang MW, Zhang JG, Zheng L, Liu SM, Yu GY. Accuracy evaluation of a 3D-printed individual template for needle guidance in head and neck brachytherapy. *J Radiat Res.* Nov 2016;57(6):662-667.

13. Cox JD, Stetz J, Pajak TF. Toxicity criteria of the Radiation Therapy Oncology Group (RTOG) and the European Organization for Research and Treatment of Cancer (EORTC). Int J Radiat Oncol Biol Phys. Mar 30 1995;31(5):1341-1346.

14. Eisenhauer EA, Therasse P, Bogaerts J, et al. New response evaluation criteria in solid tumours: revised RECIST guideline (version 1.1). Eur J Cancer. Jan 2009;45(2):228-247.

15. Martinez Trufero J, Pajares Bernad I, Torres Ramon I, Hernando Cubero J, Pazo Cid R. Desmoid-Type Fibromatosis: Who, When, and How to Treat. *Curr Treat Options Oncol.* May 2017;18(5):29.

16. Kasper B, Baumgarten C, Garcia J, et al. An update on the management of sporadic desmoid-type fibromatosis: a European Consensus Initiative between Sarcoma PAtients EuroNet (SPAEN) and European Organization for Research and Treatment of Cancer (EORTC)/Soft Tissue and Bone Sarcoma Group (STBSG). Ann Oncol. Oct 1 2017;28(10):2399-2408.

17. Hoos A, Lewis JJ, Urist MJ, et al. Desmoid tumors of the head and neck-a clinical study of a rare entity. *Head Neck.* Dec 2000;22(8):814-821.

18. Miyashita H, Asoda S, Soma T, et al. Desmoid-type fibromatosis of the head and neck in children: a case report and review of the literature. *J Med Case Rep.* Jun 10 2016;10:173.

19. Nuyttens JJ, Rust PF, Thomas CR, Jr., Turrisi AT, 3rd. Surgery versus radiation therapy for patients with aggressive fibromatosis or desmoid tumors: A comparative review of 22 articles. *Cancer.* Apr 1 2000;88(7):1517-1523.

20. Risoud M, Mortuaire G, Leroy X, Leblond P, Fayoux P. Desmoid tumours of the head and neck in children: Review of management. *Eur Ann Otorhinolaryngol Head Neck Dis.* May 2017;134(3):155-160.

21. Rutenberg MS, Indelicato DJ, Knapik JA, et al. External-beam radiotherapy for pediatric and young adult desmoid tumors. *Pediatr Blood Cancer*. Sep 2011;57(3):435-442.

22. Shkalim Zemer V, Toledano H, Kornreich L, et al. Sporadic desmoid tumors in the pediatric population: A single center experience and review of the literature. J Pediatr Surg. Oct 2017;52(10):1637-1641.

23. Merchant TE, Nguyen D, Walter AW, Pappo AS, Kun LE, Rao BN. Long-term results with radiation therapy for pediatric desmoid tumors. *Int J Radiat Oncol Biol Phys.* Jul 15 2000;47(5):1267-1271.

24. Fiore M, Colombo C, Radaelli S, et al. Hormonal manipulation with toremifene in sporadic desmoid-type fibromatosis. *Eur J Cancer.* Dec 2015;51(18):2800-2807.

25. Skapek SX, Anderson JR, Hill DA, et al. Safety and efficacy of high-dose tamoxifen and sulindac for desmoid tumor in children: results of a Children's Oncology Group (COG) phase II study. *Pediatr Blood Cancer*. Jul 2013;60(7):1108-1112.

26. Sparber-Sauer M, Orbach D, Navid F, et al. Rationale for the use of tyrosine kinase inhibitors in the treatment of paediatric desmoid-type fibromatosis. Br J Cancer.May 2021;124(10):1637-1646.

27. Kwon J, Lee JH, Lee YH, et al. Whole-genome and Transcriptome Sequencing Identified NOTCH2 and HES1 as Potential Markers of Response to Imatinib in Desmoid Tumor (Aggressive Fibromatosis): A Phase II Trial Study. *Cancer Res Treat.* Jan 17 2022.

28. Eisenstein M. The declining art of brachytherapy. Nature. Oct 2019;574(7780):S81.

29. Chen P, Wu WJ, Yi ZQ, Ma XL, Zhao WH, Zhang JG. (125) I interstitial brachytherapy in management of pediatric skull base tumors. *Pediatr Blood Cancer*. May 2019;66(5):e27622.

30. Mao MH, Zheng L, Wang XM, et al. Surgery combined with postoperative (125) I seed brachytherapy for the treatment of mucoepidermoid carcinoma of the parotid gland in pediatric patients. *Pediatr Blood Cancer.* Jan 2017;64(1):57-63.

31. Li J, Zhang J, Lyu XM, Huang MW, Zheng L, Zhang JG. Efficacy of surgery combined with postoperative (125) I interstitial brachytherapy for treatment of acinic cell carcinoma of the parotid gland in children and adolescents. *Pediatr Blood Cancer.* Jul 2020;67(7):e28343.

32. Wu WJ, Huang MW, Zhang GH, et al. Mandibular growth in survivors of pediatric parotid gland carcinoma treated with interstitial brachytherapy. *Pediatr Blood Cancer*.Sep 2018;65(9):e27223.

33. Assad WA, Nori D, Hilaris BS, Shiu MH, Hajdu SI. Role of brachytherapy in the management of desmoid tumors. *Int J Radiat Oncol Biol Phys.* Jun 1986;12(6):901-906.

34. Fontanesi J, Mott MP, Kraut MJ, Lucas DP, Miller PR. The role of postoperative irradiation in the treatment of locally recurrent incompletely resected extra-abdominal desmoid tumors. *Sarcoma.* 2004;8(2-3):83-86.

35. Fan Y, Huang MW, Zheng L, Zhao YJ, Zhang JG. Three-dimensional verification of (1)(2)(5)I seed stability after permanent implantation in the parotid gland and periparotid region. *Radiat Oncol.* Nov 24 2015;10:242.

36. Sundaram M, McGuire MH, Schajowicz F. Soft-tissue masses: histologic basis for decreased signal (short T2) on T2-weighted MR images. *AJR Am J Roentgenol.* Jun 1987;148(6):1247-1250.

Figures

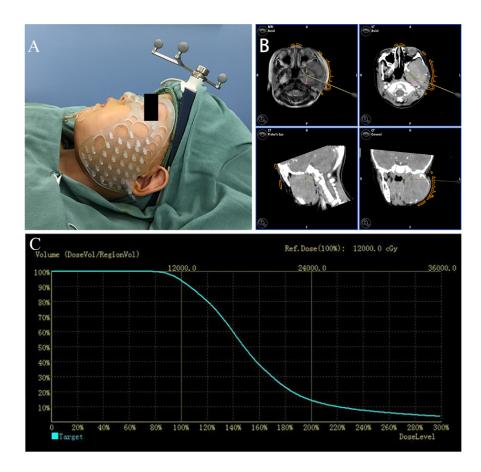

Figure 1

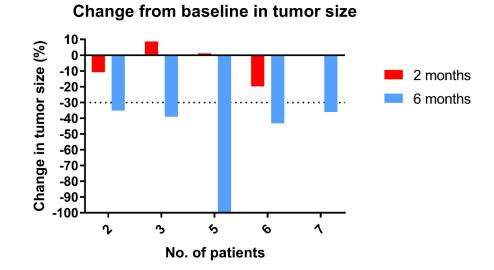

Figure 2

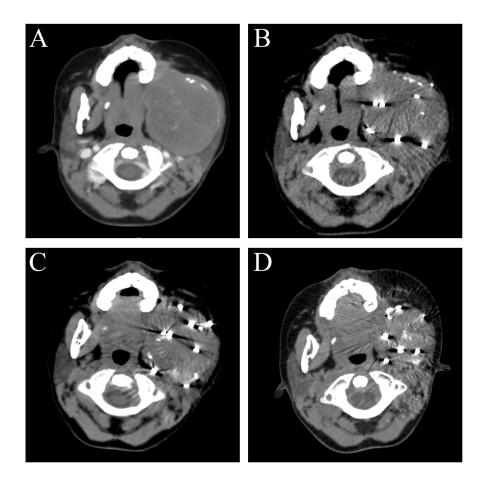



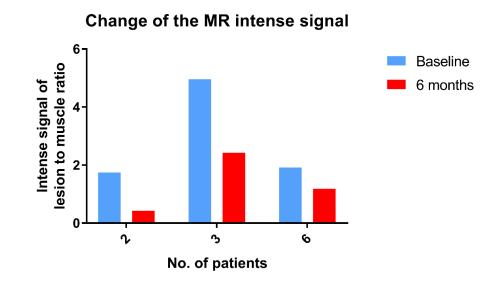

Figure 4

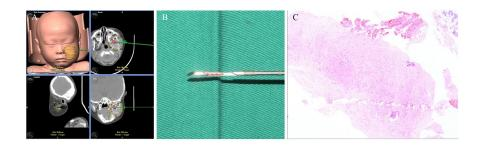

Figure 5

Legends

Figure 1 The procedure of the brachytherapy. A,B) Brachytherapy was performed with the help of farinfrared navigation guidance system and three-dimensional printed individual templates, C) The postimplant dosimetry parameters were then calculated.

Figure 2 Change from baseline in tumor size. Five cases with desmoid tumor underwent sole brachytherapy and the number of cases with radiological partial and complete response were 4 and 1.

Figure 3 The follow-up computed tomography image of case with partial response. A) Baseline, B) 2 days after brachytherapy, C) 2 months follow-up D) 6 months follow-up.

Figure 4 Change of the magnetic resonance intense signal. Magnetic resonance images from 3 cases underwent sole brachytherapy showed decline in the intense signal of lesion to muscle ratio.

Figure 5 The procedure of pathological examination. A,B) Core-needle aspiration was performed with the help of far-infrared navigation guidance system, C) No tumor cell was found in the specimen.

Table 1 Patients' characteristics.

Hosted file

Table 1.docx available at https://authorea.com/users/495193/articles/577006-long-term-result-of-125-i-seed-brachytherapy-for-pediatric-desmoid-tumor-in-the-head-and-neck