Delayed, Recurrent Bile Leak from Isolated Right Posterior Sectoral Duct Injury After Laparoscopic Cholecystectomy: An Unusual Presentation

Amit Sharma¹, Brianna Ruch¹, Yahya Alwatari¹, Sonia Lele¹, and Doumit BouHaidar¹ VCU Health

June 14, 2022

Abstract

Bile leak after cholecystectomy is associated with significant comorbidity. Biliary duct variant anatomy can complicate identification and management. We report a very rare presentation of recurrent delayed bile leaks years after laparoscopic cholecystectomy secondary to missed right posterior sectoral bile duct injury. Surgical intervention was required after failure of conservative management.

Key clinical message: Right posterior sectoral duct injury should be considered in patients presenting with a delayed recurrent bile leak. Deep dissection into liver parenchyma during gallbladder fossa dissection should be avoided to prevent occurrence of such injuries.

Introduction

Clinically significant bile leaks complicate about 0.3–2.7% of cholecystectomies¹. Biliary tree anomalies may be present in up to 25% of the patient population and aberrant right hepatic ducts are the most common². While a majority of bile leaks originate from the cystic duct (CD) stump or the subvesical duct of Luschka¹, those from aberrant sectoral bile ducts are rarely discussed.

Aberrant sectoral duct arises most commonly from the right liver segments and drain into the common hepatic duct (CHD) or CD. These ducts can represent the only route of biliary drainage for the portion of the right hepatic lobe they drain. From a surgical stand-point, the most clinically relevant sectoral variant to consider is when the CD runs alongside a low-lying aberrant right sectoral duct, most commonly the right posterior sectoral duct (RPSD), which drains segments 6 and 7. It is present in 4.8–8.4% of the population². Injuries to these ducts are likely underreported since they may be asymptomatic and often unrecognized as the injured area atrophies over time.

We present an unusual case of right posterior sectoral bile duct injury that presented as a delayed, recurrent bile leak, two and seven years after laparoscopic cholecystectomy discussing challenges with diagnosis and management.

Case Report

A 62-year-old female was referred to our surgical clinic for evaluation of recurrent bile leak following an uneventful laparoscopic cholecystectomy 7-years ago, at an outside hospital. The patient had remained asymptomatic for about two years post-cholecystectomy when she developed right upper quadrant abdominal pain. A perihepatic fluid collection was percutaneously drained and was consistent with a bile leak. She then underwent an endoscopic retrograde cholangiopancreatography (ERCP) with sphincterotomy and biliary stent placement. Additionally, percutaneous transhepatic biliary drainage was performed due to the

persistence of bile leak in the external drain (images from the outside hospital were not available). After several weeks, she had an eventual resolution of the bile leak followed by the removal of all the drains and the stent. The patient remained asymptomatic for another 5 years before presenting to our gastroenterology department with a recurrent bile leak for which a percutaneous drain had been placed.

The patient presenting symptoms included sharp right upper quadrant abdominal pain radiating to right lower quadrant and shoulders. Associated symptoms included abdominal distension, diarrhea, nausea, and low-grade fever. At initial presentation, liver function tests showed an AST of 269 units/L, ALT of 210 units/L, alkaline phosphatase of 146 units/L, and bilirubin (total) of 1.5 mg/dL (conjugated of 0.7 mg/dL). CBC demonstrated an initial leukocytosis (14.1 10e9/L). The WBC count was normal (9.7 10e9/L) on repeat draw after 24 hours. The patient's treatment included prophylactic antibiotics course.

She underwent an initial ERCP which showed irregular contrast filling in the gallbladder fossa consistent with a leak possibly from an isolated right posterior sectoral duct (**Figure 1A**). An internal biliary stent was placed to create an alternative path for bile flow and promote spontaneous closure of the leak. A repeat ERCP two months later showed persistent leakage from the right posterior sectoral duct, and the patient continued to have 20 - 40 ml/d of bilious output in her percutaneous drain, indicating a failure of conservative management. An abdominal CT performed at this time demonstrated an appropriately placed biliary stent traversing the common bile duct, and a right upper quadrant drainage catheter terminating in the gallbladder fossa (**Figure 2 A&B**). Amorphous complex fluid attenuation was also visible in the gallbladder fossa and a continued leak was suspected. The patient consented to an exploratory laparotomy for possible isolation and ligation or reconstruction of the leaking bile duct versus a partial wedge hepatic resection if the leaking duct was not identified.

Exploration was performed via a right subcostal incision. The percutaneous catheter was tracked into a chronic abscess cavity along the inferior edge of the liver and overlying the gallbladder fossa. The cavity was de-roofed and about 10 ml of bilio-purulent fluid was drained. The common bile duct was identified. After debridement of the abscess cavity and irrigation with copious amounts of neomycin/bacitracin antibiotic solution, a pinpoint (3 mm diameter) area of bile leak was identified in the gallbladder fossa. This was probed with coronary dilators and confirmed to be the offending bile duct branch. The overlying scar tissue was excised and the freshened edges of the duct were oversewn using multiple interrupted 5-0 Polydioxanone sutures. The percutaneous drain was removed and a 19-Fr surgical drain was placed.

The patient had an uncomplicated recovery. The surgical drain was removed on postoperative day 10 in the clinic. An ERCP was performed 6-weeks after surgery and the biliary stent was removed (**Figure 1B**). 24 months after surgery, the patient continues to do well without any evidence of bile leak, (serum total bilirubin of 0.6 mg/dL and serum ALP 100 units/L).

Discussion

We report a very rare presentation of recurrent bile leak after cholecystectomy in context of aberrant anatomy that failed conservative management and required surgical intervention with good patient outcome. The exact etiology of this delayed bile leak is unclear; however, we postulate that it may be secondary to a likely tangential thermal injury to a superficial right posterior sectoral duct during dissection at the gallbladder fossa during index laparoscopic cholecystectomy.

Timing of presentation of bile ducts injury after cholecystectomy can be variable. If the duct injury is not recognized intraoperatively, postoperative bile leaks result in patients' reported symptoms of abdominal pain, nausea, loss of appetite and lethargy. Posterior sectoral duct injuries may escape detection and opacification on intraoperative cholangiogram or postoperative ERCP due to the lack of communication of the injured ducts with the main biliary channels, thereby rendering angiographic assessment challenging. Diagnosis presents the most significant barrier to prompt treatment and such injuries should be suspected when a bile leak persists despite "normal" cholangiography and there is a presumed failure of a "CD stump leak" closure after biliary stent placement². In addition, anatomical variation of the biliary tree is not uncommon and can increase risk for ductal injuries³. Surgeon awareness of the variant biliary branching is essential to decrease

risk of accidental damage during cholecystectomy and prevent it's associated significant morbidity⁴.

While most bile leaks after cholecystectomy can be managed conservatively via ERCP and biliary stent placement, alternative treatment options must be explored when conservative managements fail. The case presentation in our patient and repeat ERCP was most consistent with leak from rare anatomic variations of the right posterior sectoral duct system, which denotes class V for individual right sectoral bile duct injury according to the Bismuth-Strasberg system for classifying iatrogenic bile duct injuries⁵.

Perera et al proposed that nonoperative management is feasible in the majority of patients with leaks secondary to right posterior sectoral duct injuries via percutaneous drain placement and endoscopic stenting⁶. In cases where the leak persists, operative intervention should be sought. Although hepatic abscess can be resulted with posterior sectoral bile duct ligation, it can be safely considered in small duct size as performed in our case⁶. Partial hepatic resection or biliary reconstruction via Roux-en-Y hepaticojejunostomy might be required based on intraoperative assessment, biliary anatomy, underlying liver disease and patient comorbidities⁷.

Conclusion

We conclude that subvesical bile duct injury may rarely present with delayed abdominal pain and fever after cholecystectomy. Avoiding deep dissection into liver parenchyma and staying close to the gallbladder can potentially avert injury to these ducts. Subvesical bile duct leaks that cannot be managed by endoscopic biliary stenting and external drains may need surgical intervention for definitive control of the bile leak.

Figures legend

Figure 1. (A) Preoperative ERCP with irregular contrast filling near the gallbladder fossa consistent with bile leak from a right posterior sectoral duct branch (solid white arrow). Cystic duct remnant (dashed arrow) is seen without any evidence of a leak. (B) Postoperative ERCP after removal of the biliary stent showing no evidence of bile leak in the gallbladder fossa.

Figure 2. Preoperative abdominal CT demonstrating biliary stent in common bile duct (A). A right upper quadrant abdominal drainage catheter is in place and terminates in the gallbladder fossa (B).

Funding: None

Conflicts of interest: None

Consent: Written informed consent was obtained from the patient to publish this report in accordance with the journal's patient consent policy

Author's contribution: Drs. Sharma, Ruch, Alwatari, Bouhaidar, and Ms. Lele were responsible for the manuscript design, and data acquisition. All authors contributed to drafting the manuscript, revising it critically, and provided approval of the final manuscript version

References

- 1. Ahmad F, Saunders RN, Lloyd GM, et al. An algorithm for the management of bile leak following laparoscopic cholecystectomy. *Ann R Coll Surg Engl* 2007; 89: 51-56. 2007/02/24. DOI: 10.1308/003588407x160864.
- 2. Babel N, Sakpal SV, Paragi P, et al. Iatrogenic bile duct injury associated with anomalies of the right hepatic sectoral ducts: a misunderstood and underappreciated problem. *HPB Surg* 2009; 2009: 153269. 2009/09/16. DOI: 10.1155/2009/153269.
- 3. Crist DW, Gadacz TR. Laparoscopic anatomy of the biliary tree. Surg Clin North Am. 1993;73(4):785-798. doi:10.1016/s0039-6109(16)46085-8
- Meyer N, Al-Katib S, Sokhandon F. Cholecystohepatic Duct: A Biliary Duct Variant Resulting in Postcholecystectomy Bile Leak-Case Report and Review of Normal and Common Variant Biliary Anatomy. Case Rep Radiol. 2019;2019:6812793. Published 2019 Jun 17. doi:10.1155/2019/6812793

- 5. Lubikowski J, Piotuch B, Stadnik A, Przedniczek M, Remiszewski P, Milkiewicz P, Silva MA, Wojcicki M. Difficult iatrogenic bile duct injuries following different types of upper abdominal surgery: report of three cases and review of literature. BMC surgery. 2019 Dec;19(1):1-9.
- 6. Perera MT, Monaco A, Silva MA, et al. Laparoscopic posterior sectoral bile duct injury: the emerging role of nonoperative management with improved long-term results after delayed diagnosis. *Surg Endosc* 2011; 25: 2684-2691. 2011/03/19. DOI: 10.1007/s00464-011-1630-4.
- Vasiliadis K, Moschou E, Papaioannou S, et al. Isolated aberrant right cysticohepatic duct injury during laparoscopic cholecystectomy: Evaluation and treatment challenges of a severe postoperative complication associated with an extremely rare anatomical variant. Ann Hepatobiliary Pancreat Surg 2020; 24: 221-227. 2020/05/28. DOI: 10.14701/ahbps.2020.24.2.221.

Hosted file

Title Page.docx available at https://authorea.com/users/468037/articles/561902-delayed-recurrent-bile-leak-from-isolated-right-posterior-sectoral-duct-injury-after-laparoscopic-cholecystectomy-an-unusual-presentation

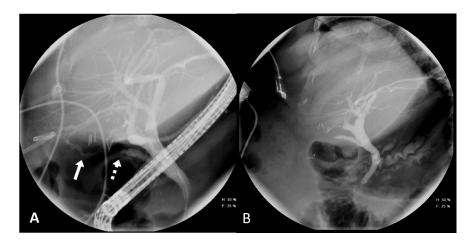

Figure 1: **Figure 1. (A)** Preoperative ERCP with irregular contrast filling near the gallbladder fossa consistent with bile leak from a right posterior sectoral duct branch (solid white arrow). Cystic duct remnant (dashed arrow) is seen without any evidence of a leak. **(B)** Postoperative ERCP after removal of the biliary stent showing no evidence of bile leak in the gallbladder fossa.

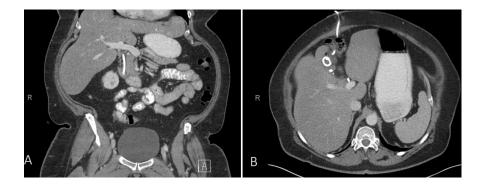

Figure 2: Figure 2. Preoperative abdominal CT demonstrating biliary stent in the common bile duct (A). A right upper quadrant abdominal drainage catheter is in place and terminates in the gallbladder fossa (B).