

# CASE REPORT: Coronavirus with acute kidney injury

Asieh Aref<sup>1</sup>

<sup>1</sup>Jundi Shapur University

March 6, 2022

## Abstract

Known case COVID-19 is with the appearance of acute kidney injury with no previous history. Pathology studies mainly showed histological findings are consistent with thrombotic microangiopathy. With a high prevalence of comorbidities such as acute kidney injury, patients could suffer from severe forms of COVID-19.

CASE REPORT: Coronavirus with acute kidney injury

**Asieh Aref**<sup>1</sup>, **Mohammad Sakiani**<sup>2</sup>, **Mohsen Maleknia**<sup>3</sup>, **Hashem kazemi**<sup>4</sup>, **Zahra Shahpouri Aarani**<sup>5</sup>

## Corresponding author

**Asieh Aref**aref-a@ajums.ac.ir

<sup>1</sup>ssistant professor of internal medicine, department of internal medicine, school of medicine golestan hospital, Ahvaz Jundishapur University of medical sciences,

**Asieh Aref**drarefasieh@gmail.com

<sup>2</sup>, <sup>3</sup> Student Research Committee, Ahvaz Jundishapur University of Medical Sciences, Ahvaz, Iran

**Mohsen Maleknia** maleknia.m94@gmail.com

**Mohammad sakiani** mohammadsakiani@gmail.com

<sup>4</sup> Noor Medical Genetic Laboratory, Khuzestan Ahvaz, Iran

<sup>4</sup>Department of Biology, Dezful Branch, Islamic Azad University, Dezful, Iran.

**Hashem kazemi**hashemkazmi@yahoo.com

<sup>5</sup> Department of Genetics, Faculty of Science, Shahid Chamran University of Ahvaz, Ahvaz, Iran.

**Zahra Shahpouri Arani** Zahra\_30sh@yahoo.com

## Auhors' contributions

**Asieh Aref**

Abstract

Known case COVID-19 is with the appearance of acute kidney injury with no previous history. Pathology studies mainly showed histological findings are consistent with thrombotic microangiopathy. With a high prevalence of comorbidities such as acute kidney injury, patients could suffer from severe forms of COVID-19.

Introduction

Coronavirus disease (COVID-19) is a newly discovered contagious disease caused by severe acute respiratory syndrome (SARS)–coronavirus (CoV)-2 virus, primarily manifesting as an acute respiratory illness with interstitial and alveolar pneumonia, but it can affect multiple organs such as the kidney, heart, digestive tract, blood, and nervous system. The rapidly spreading outbreak, which first emerged in Wuhan, Hubei Province, China, in December 2019, has since been declared a global pandemic(1). The common clinical presentations of COVID-19 are fever (98%), cough (76%), and myalgia and fatigue (18% each), with accompanying leucopenia (25%), and lymphopenia (63%). Symptoms of upper respiratory infection with rhinorrhea and productive cough are uncommon, except in children. About 16% to 20% of cases have been classified as severe or critical(2). Early reports suggested a lower incidence (3%–9%) of AKI in those with COVID-19 infection(3, 4). Recent reports, however, have shown a higher frequency of renal abnormalities. A study of 59 patients with COVID-19 found that 34% of patients developed massive albuminuria on the first day of admission, and 63% developed proteinuria during their stay in hospital(5). Blood urea nitrogen was elevated in 27% overall and in two-thirds of patients who died. Computed tomography scan of the kidneys showed reduced density, suggestive of inflammation, and edema. AKI was an independent risk factor for patients' in-hospital mortality(6).

### Case presentation

A 37-year-old woman patient, without a previous history of AKI, was admitted to Razi Hospital in Ahvaz for 10 days in April 2020 with two positive COVID PCR and Cr11creatinine= 0.8. She was treated with naproxen and hydroxychloroquine. After the symptoms of fever and dyspnea disappeared and the COVID PCR test was negative, she was discharged.

On April 23, 2020, the patient presented with symptoms of weakness, lethargy, and lower extremity edema. The COVID PCR test was negative and two creatinine tests were performed (1.7 and 2.1). The patient's echocardiography showed EF = 50-55% and mild PE (Fig. A).

She was sent to Golestan Hospital with high creatinine and acute kidney injury. The result of the patient's echocardiography was the same. From April 27 to 29, she received two doses of prednisolone (1g). Kidney biopsy and secondary tests were performed for the patient. The results of the second test were normal and the results are shown in Table 1.

Four days later, the patient was discharged from the hospital with a prescription, including Nephrovit, Folic acid, erythropoietin, Prednisolone 75 mg and Allopurinol.

The next day, the patient returned to the hospital with symptoms of dyspnea and a productive cough. She had symptoms of fever (37.8), 80% o2 sat22O2 saturation, abdominal distension and ascites, three plus-limb edema (Anasarca edema), and Fine Crackles (rales) to the apex of both lungs. TAP ascites fluid was performed for the patient (Table 2). The results of the patient's body fluid test (ascites) showed high protein and high SAAG33serum ascites albumin gradient.

According to counseling for the treatment of lung problems caused by a coronavirus, the patient was transferred to the ICU isolation ward. She was prescribed meropenem modified dose, vancomycin modified dose, furosemide, serum TNG (nitroglycerin), and prednisolone (50 mg).

According to the nephrologist's advice (suspected PCP), prednisolone and co-trimoxazole injection were started for the patient. Chest CT showed pleural congestion in the patient(Fig.B).

The next morning, IVIG was prescribed to the patient, but before receiving IVIG, the patient had decrease o2sat, leading to respiratory dystrophy. Intubation was performed for her, but the patient died. Two days later, the COVID PCR test was positive.

Results of kidney biopsy showed histological findings are consistent with thrombotic microangiopathy (Fig.C).

In terms of glomeruli, a maximum number of 27 glomeruli are seen in serial sections examined. The glomeruli show mild enlargement with a simplification of tuft architecture due to segmental to global mesangial expansion with a fluffy abd hyaline appearance (mesangiolysis). Mesangial cells are not proliferated. Glomerular

capillaries are mostly devoid of RBCs and show a narrowing of lumen due to endothelial swelling. Rare fragmented RBCs or fibrin thrombi are seen in a few capillaries and hilar arterioles. Capillary walls show irregularity and corrugation of contours.

In terms of Tubules, degenerative vacuolization of renal tubular epithelial cells are seen in some of the proximal tubule profiles.

## Discussion

Tens of thousands of humans were infected with severe acute respiratory syndrome coronavirus 2 (SARS-CoV-2) within a short period of time, and the infection spread quickly across China and throughout the world. Acute kidney injury (AKI) is one of the important complications of the 2019 novel coronavirus disease (COVID-19), occurring in 0.5–7% of cases and in 2.9–23% of ICU patients(7, 8). Wong et al(9) showed AKI was uncommon in COVID-19. SARS-CoV-2 infection does not result in AKI, or aggravate CKD in the COVID-19 patients. In our case report, the patient had no history of acute kidney injury, but COVID-19 infection resulted in AKI.

The exact mechanism of kidney involvement is unclear. Postulated mechanisms include sepsis leading to cytokine storm syndrome or direct cellular injury due to the virus. Angiotensin converting enzyme (ACE) and dipeptidyl peptidase-4, both expressed on renal tubular cells, were identified as binding partners for SARS-CoV and MERS-CoV, respectively(10, 11). Viral RNA has been identified in kidney tissue and urine in both infections(12). Recently, Zhong's lab in Guangzhou successfully isolated SARS-CoV-2 from the urine sample of an infected patient, suggesting the kidney as the target of this novel coronavirus(13). Also, Similar to SARS-CoV infection, the spike (S) protein of SARS-CoV-2 binds to angiotensin-converting enzyme 2 (ACE2), a host cell receptor, and the S protein is activated and cleaved by cellular transmembrane serine proteases (TMPRSSs), allowing the virus to release fusion peptides for membrane fusion(14, 15). Therefore, the coexpression of ACE2 and TMPRSSs is a key determinant for the entry of SARS-CoV-2 into host cells and improves host conditions for coronavirus.

pan et al(15) clearly identified podocytes and proximal straight tubule cells as kidney host cells. Podocytes and proximal straight tubule cells play critical roles in urine filtration, reabsorption, and excretion. Notably, podocytes are particularly vulnerable to viral and bacterial attacks, and podocyte injury easily induces heavy proteinuria(16). So, the cytopathic effects of SARS-CoV-2 on podocytes and proximal straight tubule cells may cause AKI in patients with COVID-19, especially in patients with SARS-CoV-2 infection in blood samples. Therefore, we need to pay more attention to the early monitoring of renal function and cautiously handle the urine of COVID-19 patients with AKI to prevent accidental infection.

## Conclusion

We have presented the reported case of COVID-19 with AKI. Overall, with a high prevalence of comorbidities such as acute kidney injury, patients could suffer from severe forms of COVID-19. In patients with COVID-19 besides the risk of respiratory failure, the danger of acute kidney injury should be considered as well. Also, COVID-19 can show acute kidney injury symptoms that patients without a history.

## Consent

Written informed consent was obtained from the patient for publication of this Case report and any accompanying images.

## Acknowledgments

We are grateful to the Amir Hossein Sina (MD, AP-CP, Dramirhoseinsina@yahoo.com) for accompanied us in this article.

## References

1. Naicker S, Yang C-W, Hwang S-J, Liu B-C, Chen J-H, Jha V. The Novel Coronavirus 2019 epidemic and kidneys. *Kidney International*. 2020;97(5):824-8.

2. Huang C, Wang Y, Li X, Ren L, Zhao J, Hu Y, et al. Clinical features of patients infected with 2019 novel coronavirus in Wuhan, China. *The lancet*. 2020;395(10223):497-506.
3. Chen N, Zhou M, Dong X, Qu J, Gong F, Han Y, et al. Epidemiological and clinical characteristics of 99 cases of 2019 novel coronavirus pneumonia in Wuhan, China: a descriptive study. *The Lancet*. 2020;395(10223):507-13.
4. Guan W, Ni Z, Hu Y, Liang W, Ou C, He J, et al. China medical treatment expert group for covid-19. Clinical characteristics of coronavirus disease 2019 in China. *N Engl J Med*. 2020;382(18):1708-20.
5. Li Z, Wu M, Guo J, Yao J, Liao X, Song S, et al. Caution on kidney dysfunctions of 2019-nCoV patients. *MedRxiv*. 2020.
6. Cheng Y, Luo R, Wang K, Zhang M, Wang Z, Dong L, et al. Kidney impairment is associated with in-hospital death of COVID-19 patients. *MedRxiv*. 2020.
7. Yang X, Yu Y, Xu J, Shu H, Liu H, Wu Y, et al. Clinical course and outcomes of critically ill patients with SARS-CoV-2 pneumonia in Wuhan, China: a single-centered, retrospective, observational study. *The Lancet Respiratory Medicine*. 2020.
8. Bai Y, Yao L, Wei T, Tian F, Jin D-Y, Chen L, et al. Presumed asymptomatic carrier transmission of COVID-19. *Jama*. 2020;323(14):1406-7.
9. Wang L, Li X, Chen H, Yan S, Li D, Li Y, et al. Coronavirus disease 19 infection does not result in acute kidney injury: an analysis of 116 hospitalized patients from Wuhan, China. *American journal of nephrology*. 2020;51(5):343-8.
10. Li W, Moore MJ, Vasilieva N, Sui J, Wong SK, Berne MA, et al. Angiotensin-converting enzyme 2 is a functional receptor for the SARS coronavirus. *Nature*. 2003;426(6965):450-4.
11. Raj VS, Mou H, Smits SL, Dekkers DH, Müller MA, Dijkman R, et al. Dipeptidyl peptidase 4 is a functional receptor for the emerging human coronavirus-EMC. *Nature*. 2013;495(7440):251-4.
12. Ding Y, He L, Zhang Q, Huang Z, Che X, Hou J, et al. Organ distribution of severe acute respiratory syndrome (SARS) associated coronavirus (SARS-CoV) in SARS patients: implications for pathogenesis and virus transmission pathways. *The Journal of Pathology: A Journal of the Pathological Society of Great Britain and Ireland*. 2004;203(2):622-30.
13. Sun J, Zhu A, Li H, Zheng K, Zhuang Z, Chen Z, et al. Isolation of infectious SARS-CoV-2 from urine of a COVID-19 patient. *Emerging microbes & infections*. 2020(just-accepted):1-8.
14. Zhang H, Penninger JM, Li Y, Zhong N, Slutsky AS. Angiotensin-converting enzyme 2 (ACE2) as a SARS-CoV-2 receptor: molecular mechanisms and potential therapeutic target. *Intensive care medicine*. 2020:1-5.
15. Pan X-w, Da Xu HZ, Zhou W, Wang L-h, Cui X-g. Identification of a potential mechanism of acute kidney injury during the COVID-19 outbreak: a study based on single-cell transcriptome analysis. *Intensive care medicine*. 2020:1.
16. Jefferson JA, Nelson PJ, Najafian B, Shankland SJ. Podocyte disorders: core curriculum 2011. *American journal of kidney diseases*. 2011;58(4):666-77.

**Table 1**

<b>.IMMUNOASSAYS</b>	<b>AUTOIMINNE</b>	<b>DISEASE</b>	
<b>TEST</b>	<b>RESULT</b>	<b>UNIT</b>	<b>NORMAL RANGE</b>
Anti GBM Ab	Negative	Titer	Up to 1.10
Anti SSA(Ro) Ab	Negative(0.2)	Ru/ml	Negative<20 Positive>=20

<b>Table 1</b>			
<b>.IMMUNOASSAYS</b>	<b>AUTOIMINNE</b>	<b>DISEASE</b>	
Anti SSB(La) Ab	Negative(0.8)	Ru/ml	Negative<20 Positive>=20
Anti dsDNA Ab	Negative(1.1)	IU/ml	Negative<30 Grey zone: 30-35 Positive>35
ANCA(P)	Negative	Index	ELISA: Negative<1.0 positive>=1.0 IF: Negative<1.10 Positive>1.10
ANCA(C)	Negative	Index	ELISA: Negative<1.0 positive>=1.0 IF: Negative<1.10 Positive>1.10
Anti CCP Ab(CPA)	Negative(0.8)	U/ml	Negative<30 Positive>=30
Anti phospholipid Ab (IgG)	Negative	U/ml	Negative<10 Positive>=10
Anti phospholipid Ab(IgM)	Negative	U/ml	Negative<10 Positive>=10
Anti Cardiolipin Ab (IgG)	Negative	U/ml	Negative<10 Positive>=10
Anti Cardiolipin Ab (IgM)	Negative	U/ml	Negative<10 Positive>=10
<b>COAGULATION</b>			
Lupus anticoagulate	37.4	sec	31-45
DRVV screan	1.3	sec	Normal: absence<1.2 Abnormal: presence>1.2
<b>Special biochemistry</b>			
C3	1.24	g/l	0.9-1.8
C4	0.256	g/l	0.09-0.39
CH50	60.0	%	Low<50 Normal 50-150 High >150
<b>Serology</b>			
RF	Negative	IU/ml	Quantitative (IU/ml) Up to 20 Qualitative: normal: negative

<b>Table 2. Body fluid</b>	<b>Test</b>		
Liquid test	Result	Unit	Normal range
Appearance	Yellow, semi clear		clear
Total cell count	68		
RBC	33		
Leukocytes	35		
Neutrophils	15	%	
Lumphocytes	20	%	
Glucose	129	Mg/dl	50-80
Protein	3.5	Mg/dl	15-45

Table 2. Body fluid	Test
Albumin	2.5
LDH	139
Other	*
The sample was xanthochromia after centrifugation.	

Fig A. Echocardiography

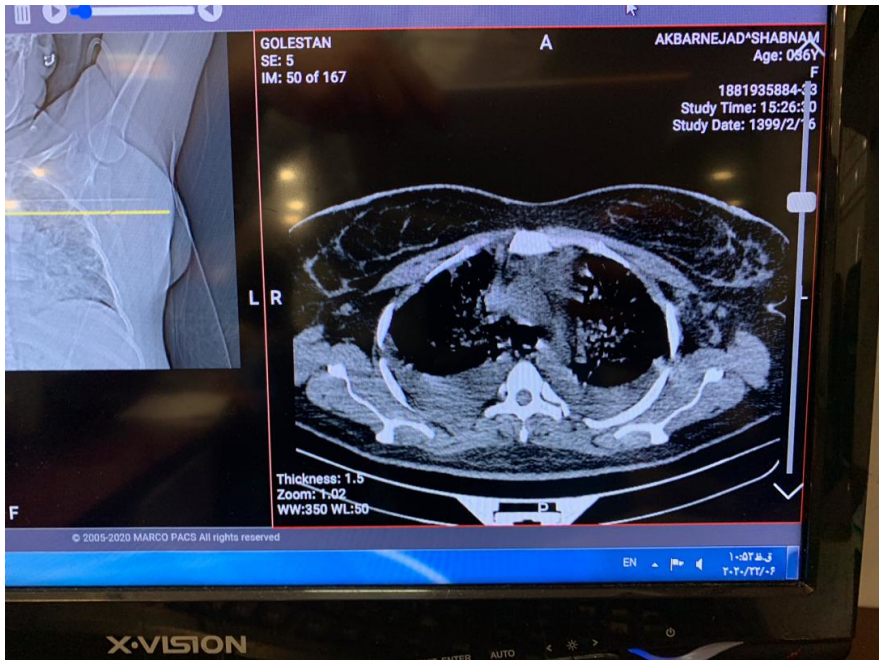

Fig B. Chest CT











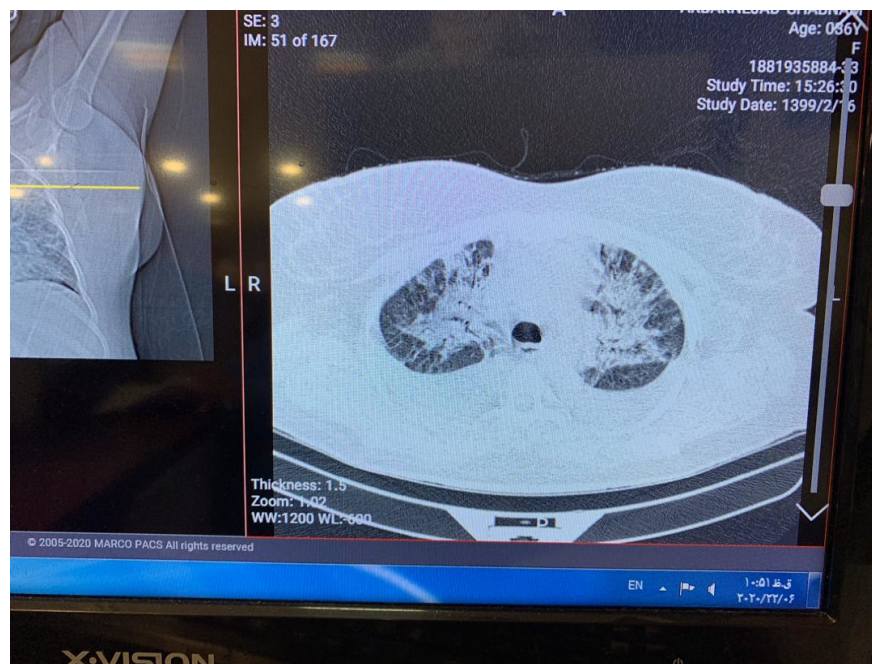

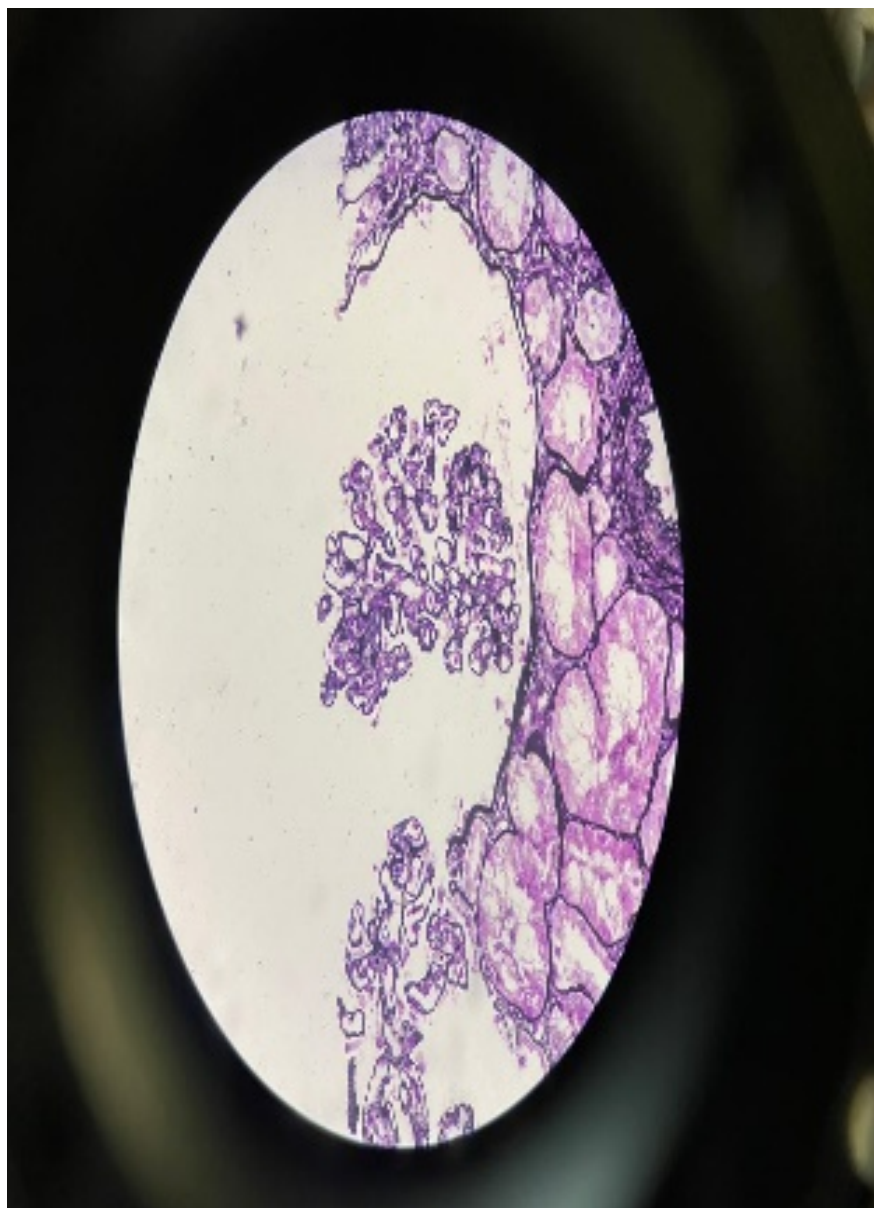

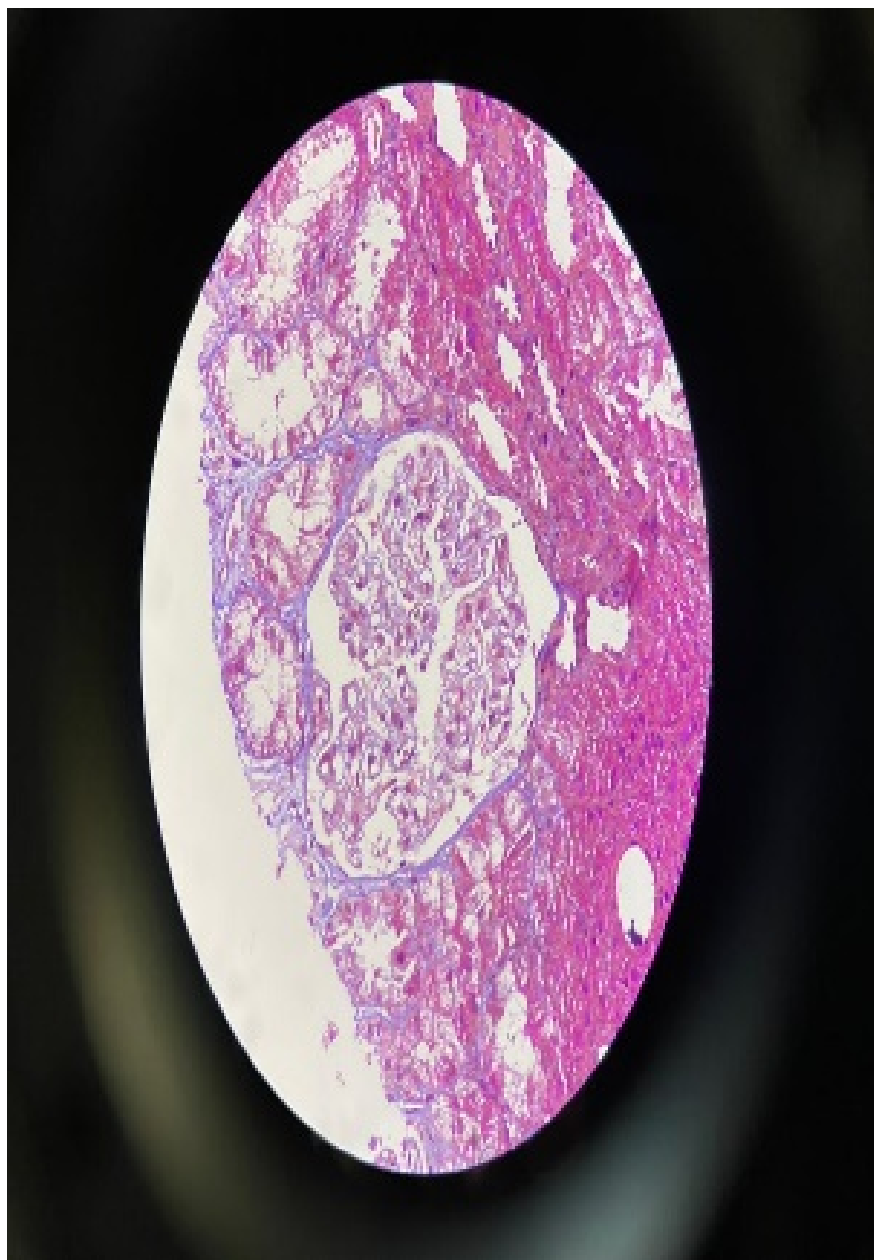

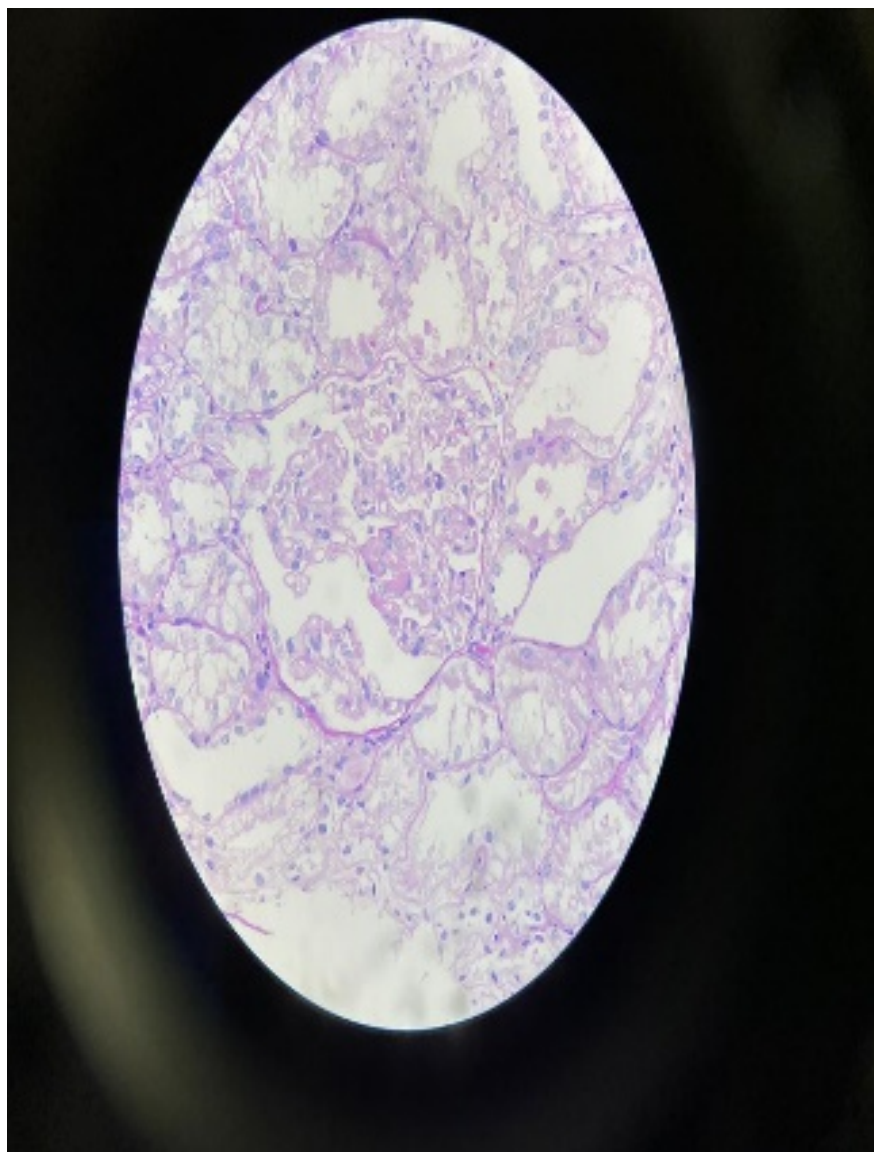

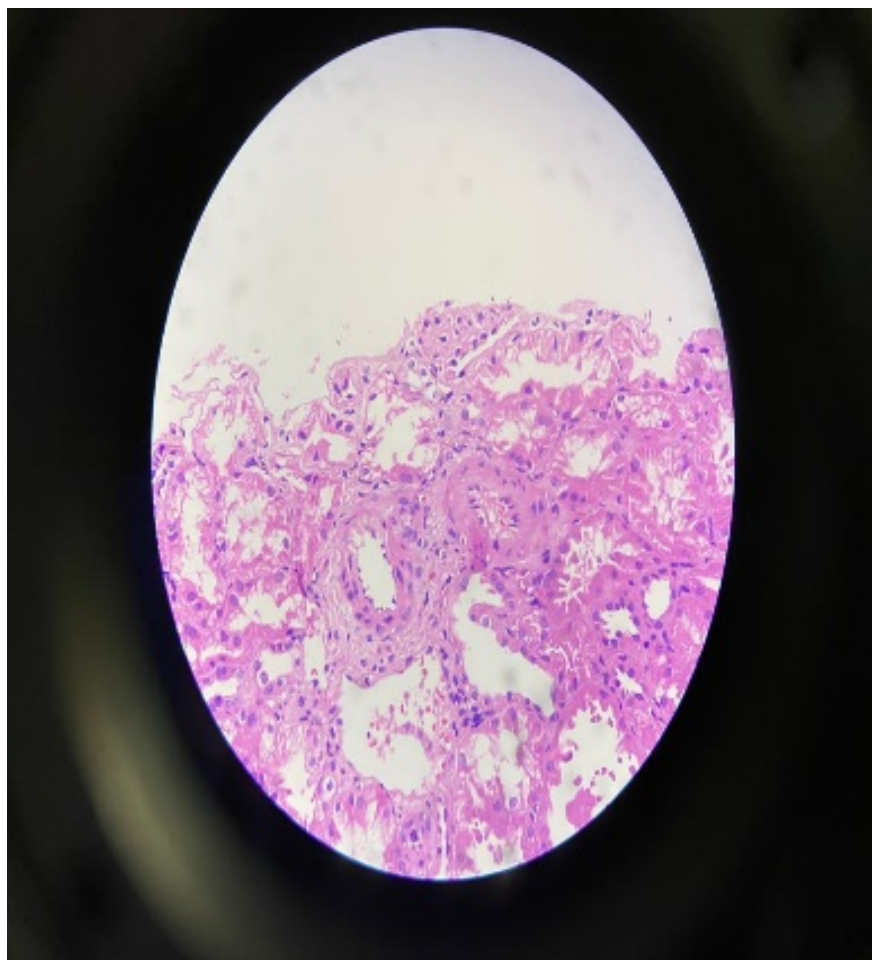

Fig C. Results of kidney biopsy