

Awake tracheal intubation: videolaryngoscopy in a pediatric institution: a case report.

james Skelly¹, Jessica Wauchope¹, Michael Colreavy¹, and Bill Walsh¹

¹Temple Street Children's University Hospital

January 10, 2022

Abstract

Formal guidelines for awake tracheal intubation have recently been published providing a streamlined process for the first time. We present a case of awake videolaryngoscopy in the pediatric setting, not previously reported. Application of guidelines and careful team preparation facilitated performance of a novel technique in our pediatric institution.

Hosted file

AVL case report 050122.odt available at <https://authorea.com/users/454746/articles/552259-awake-tracheal-intubation-videolaryngoscopy-in-a-pediatric-institution-a-case-report>



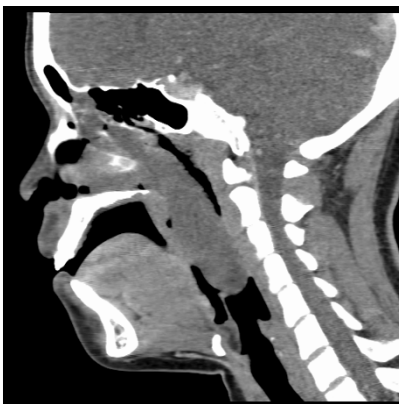

Fig.1. Sagittal CT Image showing the extent of airway obstruction caused by the polyp.