Multiple vocal fold lesions

Secundino Fernandez¹, Sol Ferran¹, and Octavio Garaycochea²

October 26, 2021

Abstract

We report the case of a 48-year-old woman, a teacher, with recurrent severe dysphonia and multiple and different lesions at the same time in her vocal folds.

Hosted file

 ${\tt MVL.docx}\ available\ at\ {\tt https://authorea.com/users/443016/articles/543108-multiple-vocal-fold-lesions}$



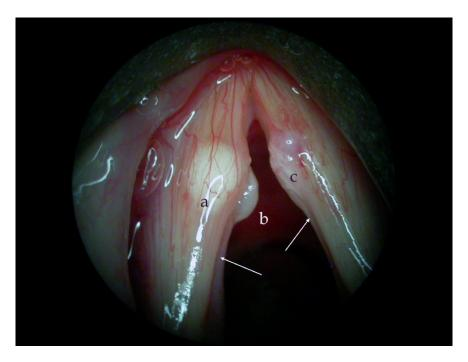

¹Clinica Universidad de Navarra

²Clinica Universitaria de Navarra